



UNIVERSIDADE DE LISBOA

Faculdade de Medicina Veterinária

RETROSPECTIVE STUDY OF THE ASSOCIATION BETWEEN NEUTERING STATUS AND
CHANGES SECONDARY TO DEGENERATIVE MITRAL VALVE DISEASE

ANA MARGARIDA RIBEIRO DA SILVA

CONSTITUIÇÃO DO JÚRI

Doutor José Paulo Pacheco Sales Luís

Doutora Luísa Maria Freire Leal Mateus

Doutor Rodolfo Assis Oliveira Leal

ORIENTADOR

Doutora Joanna Dukes-McEwan

CO-ORIENTADOR

Doutor Rodolfo Oliveira Leal

2019

LISBOA



UNIVERSIDADE DE LISBOA

Faculdade de Medicina Veterinária

RETROSPECTIVE STUDY OF THE ASSOCIATION BETWEEN NEUTERING STATUS AND
CHANGES SECONDARY TO DEGENERATIVE MITRAL VALVE DISEASE

DISSERTAÇÃO DE MESTRADO INTEGRADO DE MEDICINA VETERINÁRIA

ANA MARGARIDA RIBEIRO DA SILVA

CONSTITUIÇÃO DO JÚRI

Doutor José Paulo Pacheco Sales Luís

Doutora Luísa Maria Freire Leal Mateus

Doutor Rodolfo Assis Oliveira Leal

ORIENTADOR

Doutora Joanna Dukes-McEwan

CO-ORIENTADOR

Doutor Rodolfo Oliveira Leal

2019

LISBOA

ACKNOWLEDGEMENTS

O meu primeiro agradecimento é dirigido aos meus pais por todo o apoio que sempre me deram e por me tornarem na pessoa que sou hoje. Sem vocês eu não teria chegado aqui.

Aos meus amigos que estiveram sempre lá para mim durante todos estes anos. À Joana Bastos, João Mendes, Gonçalo Reis, Sandrine Silva, Miguel Serra, Inês Pinto e Mariana Abreu. Obrigada por todos os momentos e por serem tão espetaculares! Este percurso não teria sido o mesmo sem vocês.

Ao Chico, por estar sempre do meu lado, por me ajudar a acreditar em mim mesma e, sobretudo, pela paciência para me aturar.

À VETuna e ao 55 por serem a minha segunda família e a minha maior alegria nesta faculdade. Nunca vos esquecerei. Aos meus queridos estandartes, obrigada por todo o amor e dedicação que partilharam comigo, e por nos terem dado o prémio antes de eu sair desta casa. Foi a melhor prenda que me podiam ter dado.

Ao GOTA FMV-ULisboa que me ensinou a crescer e que me deu amigos para a vida.

A todos aqueles que me acompanharam nas noites intermináveis no Santa Maria e na Cantina Velha, obrigada por terem tornado as épocas de exame suportáveis e por me ajudarem a não desistir.

Ao meu co-orientador, Professor Rodolfo Leal, por todo o apoio que me deu e por tudo o que me ensinou.

I would also like to thank Jo, my supervisor and mentor that gave me this wonderful opportunity to join the Liverpool cardio team. To Liz, thank you for all the support you gave me and for being such a role model! This thesis wouldn't have happened without your help.

To all the Liverpool cardio team, Hannah, Fabio, Julie, Sid, Cat, Vicky and Nikki. Thank you for all your kindness and for being wonderful teachers. You always made me feel like part of the team and I couldn't be more grateful to you guys.

To Marie-Suzanne and Ivo, for being my Erasmus family and my partners in crime. Thank you for making this experience unforgettable and for being such good friends. I'm sure we will meet again!

ABSTRACT

Retrospective study of the association between neutering status and changes secondary to degenerative mitral valve disease

Myxomatous mitral valve disease is the most common cardiovascular disease reported in dogs. Although many patients may remain asymptomatic, some of them progress to left-sided congestive heart failure and develop clinical signs. Little has yet been published regarding the possible influence of the neutering status on changes secondary to myxomatous mitral valve disease. This study aims to assess a possible correlation between neutering status and myxomatous mitral valve disease.

A retrospective study was conducted and included all the cases diagnosed with myxomatous mitral valve disease, consulted at the Cardiology service of the University of Liverpool. To help assess the association between neutering status and cardiac remodelling, dogs were categorized into four groups: FE (female entire), FN (female neutered), ME (male entire) and MN (male neutered).

Retrospective review of echocardiographic data, signalment, and underlying diseases were performed. Echocardiographic measurements were made through offline analysis. Echocardiographic measurements were then compared between groups.

Five hundred and eighty-two dogs (n = 582) were included: female entire (n = 24), female neutered (n = 235), male entire (n = 115) and male neutered (n = 208).

Left ventricular internal diameter at end diastole (LVIDd), left atrial dimension to the aortic root diameter (LA:Ao) and left atrium maximal dimension to the aortic root dimension (LAmx:Ao) were significantly different between ME and MN, with ME dogs presenting higher mean values for LVIDd and higher median LA:Ao and LAmx:Ao measurements. Left ventricular internal diameter at end systole (LVIDs) was not significantly different between ME and MN. There were no significant differences between FE and FN groups.

This study shows that neutering status may influence the development of myxomatous mitral valve disease in male dogs and that entire male dogs could be at higher risk of developing cardiac remodelling secondary to myxomatous mitral valve disease. On the other hand, neutering status doesn't seem to have an influence on disease progression in female dogs.

Keywords: degenerative myxomatous mitral valve disease, dog, cardiac remodelling, echocardiography, neutering

Estudo retrospectivo da associação entre a esterilização e alterações secundárias à doença mixomatosa da válvula mitral

A doença mixomatosa da válvula mitral é a doença cardiovascular mais prevalente em cães. Apesar da maior parte dos pacientes permanecerem assintomáticos, alguns podem progredir para insuficiência cardíaca esquerda e desenvolver sinais clínicos. Até hoje, existem poucas publicações sobre o possível efeito que a esterilização possa ter no desenvolvimento da doença mixomatosa da válvula mitral. O objetivo deste estudo é avaliar se existe de facto uma relação entre a esterilização e a doença mixomatosa da válvula mitral.

Foi realizado um estudo retrospectivo que incluiu todos os casos diagnosticados com doença mixomatosa da válvula mitral consultados no serviço de Cardiologia da Universidade de Liverpool. Para avaliar a relação entre a esterilização e a presença de remodelação cardíaca, os cães foram categorizados em quatro grupos: FE (fêmeas inteiras), FN (fêmeas esterilizadas), ME (machos inteiros) e MN (machos castrados).

A história pregressa e os dados ecocardiográficos dos animais foram revistos retrospectivamente e as medidas ecocardiográficas foram obtidas por medição offline. Estas medições foram depois comparadas entre os diferentes grupos.

Quinhentos e oitenta e dois cães ($n = 582$) foram incluídos: fêmeas inteiras ($n = 24$), fêmeas esterilizadas ($n = 235$), machos inteiros ($n = 115$) e machos castrados ($n = 208$).

Nos resultados obtidos, o diâmetro interno do ventrículo esquerdo no final da diástole (LVIDd), o rácio átrio esquerdo-aorta (LA:Ao) e o rácio diâmetro máximo do átrio esquerdo-aorta (LAmx:Ao) foram estatisticamente significativos entre machos inteiros e machos castrados. Os machos inteiros apresentaram não só um LVIDd médio superior, como também uma mediana de LA:Ao e LAmx:Ao superior aos machos castrados.

Ao mesmo tempo, o diâmetro interno do ventrículo esquerdo no final da sístole (LVIDs) não mostrou ser estatisticamente significativo entre machos inteiros e machos castrados e nenhum dos parâmetros ecocardiográficos anteriormente referidos revelou ser estatisticamente significativo entre fêmeas inteiras e fêmeas esterilizadas.

Este estudo demonstra que a esterilização poderá influenciar o desenvolvimento da doença mixomatosa da válvula mitral e que os cães machos inteiros poderão apresentar um maior risco de desenvolver remodelação cardíaca secundária a esta doença. No entanto, a esterilização não aparenta influenciar a progressão desta doença em cadelas.

Palavras-chave: doença mixomatosa da válvula mitral, cão, remodelação cardíaca, ecocardiografia, esterilização

TABLE OF CONTENTS

ACKNOWLEDGEMENTS	i
ABSTRACT.....	ii
RESUMO.....	iii
TABLE OF CONTENTS	iv
LIST OF FIGURES	vi
LIST OF TABLES.....	vi
LIST OF GRAPHICS.....	vi
LIST OF ABBREVIATIONS.....	vii
I INTRODUCTION	2
II BIBLIOGRAPHIC REVIEW	3
1. Myxomatous mitral valve disease	3
1.1. The normal mitral valve complex.....	3
1.2. Macroscopic lesions and classification	4
1.3. Histopathologic features.....	5
1.4. Mitral regurgitation and cardiac remodelling.....	6
1.5. Cardiovascular sequelae secondary to myxomatous mitral valve disease.....	7
1.6. Activation of neurohormonal pathways and heart failure	8
1.7. Classification of heart disease and heart failure	9
2. Signalment	10
3. History, clinical signs and physical examination.....	10
4. Diagnostic testing	12
4.1– Cardiac biomarkers	12
4.2– Echocardiography	14
4.3– Radiography	20
4.4– Electrocardiography	22
4.5– Further diagnostic recommendations	23
5. Treatment.....	23
6. Prognosis	26
III INTRODUCTION AND OBJECTIVES	27
IV MATERIALS AND METHODS	28
1. Inclusion criteria	28
2. Clinical data.....	28
3. Echocardiographic data.....	28
4. Statistical analysis	31
V RESULTS.....	32
1. Study population.....	32

2. Echocardiographic findings.....	32
VI DISCUSSION	35
VII CONCLUSION.....	39
REFERENCES	40
ATTACHMENTS.....	49

LIST OF FIGURES

Figure 1. Right parasternal long axis four-chamber view (A) and left ventricular outflow view (B) (original)	15
Figure 2. Right parasternal short axis left ventricle view at the level of the papillary muscles (A), heart base aorta and left atrium view (B) and heart base pulmonary artery view (C) (original).....	16
Figure 3. Left parasternal five-chamber (A) and four chamber view (B) (original)	17
Figure 4. Left ventricular M-mode image (original)	17
Figure 5. Representation of a right parasternal short-axis view used for measuring the LA:Ao ratio (original).....	29
Figure 6. Representation of a right parasternal long-axis four chamber view used for measuring the LAm _{ax} :Ao ratio (original)	30
Figure 7. Representation of a M-mode image obtained from the right parasternal short axis view at the level of the papillary muscles used for measuring the LVIDd and the LVIDs (original)	30

LIST OF TABLES

Table 1. Breed prevalence among 582 dogs diagnosed with MMVD	49
---	----

LIST OF GRAPHICS

Graphic 1. Box-and-whiskers plots of LVIDd between Male Entire (ME) vs Male Neutered (MN) and Female Entire (FE) vs Female Neutered (FN).	33
Graphic 2. Box-and-whiskers plots of LVIDs between Male Entire (ME) vs Male Neutered (MN) and Female Entire (FE) vs Female Neutered (FN).	33
Graphic 3. Box-and-whiskers plots of LA:Ao between Male Entire (ME) vs Male Neutered (MN) and Female Entire (FE) vs Female Neutered (FN).	34
Graphic 4. Box-and-whiskers plots of LAm _{ax} :Ao between Male Entire (ME) vs Male Neutered (MN) and Female Entire (FE) vs Female Neutered (FN).	34

LIST OF ABBREVIATIONS

MMVD	Myxomatous mitral valve disease
VEC	Valve endothelial cell
VIC	Valve interstitial cell
RAAS	Renin-angiotensin-aldosterone system
ANP	Atrial natriuretic peptide
BNP	Brain natriuretic peptide
NT-proANP	Amino-terminal atrial natriuretic peptide
NT-proBNP	Amino-terminal brain natriuretic peptide
ACVIM	American College of Veterinary Internal Medicine
CKCS	Cavalier King Charles spaniel
cTnI	Cardiac troponin I
LAmx: Ao	Ratio of the long axis left atrium maximal dimension to the aortic root dimension
LA: Ao	Ratio of the short axis left atrial dimension to the aortic root diameter
ASE	American Society of Echocardiography
LVIDd	M-mode left ventricular internal dimension at end diastole
LVIDs	M-mode left ventricular internal dimension at end systole
FS	Fractional shortening
TDI	Tissue doppler imaging
VLAS	Vertebral left atrial size
VHS	Vertebral heart score
ACEI	Angiotensin converting enzyme inhibitors
IV	Intravascular
CRI	Constant rate infusion
PO	Per os
BW	Body weight

FE	Female entire
FN	Female neutered
ME	Male entire
MN	Male neutered
LA	Left atrium

TRAINEESHIP REPORT

During my final year as a Veterinary Medicine student from the Faculty of Veterinary Medicine of the University of Lisbon, I carried out a curricular traineeship at the Cardiology service of the University of Liverpool Small Animal Teaching Hospital, United Kingdom. This traineeship had a 4-month duration and began on the 10th September and lasted until the 21st of December.

During this time I was able to follow the cardiology team on consultations, diagnostic techniques – such as bronchoscopy, advanced echocardiography and electrocardiography – patient care and management and also several procedures – thoracocentesis, pericardiocentesis, transcatheter patent ductus arteriosus occlusion and balloon valvuloplasty. I also had the chance to participate in the weekly cardiology journal clubs, weekly radiology rounds and staff seminars. Furthermore, I was also given the chance to attend tutorials from different services of the Small Animal Teaching Hospital – such as Cardiology, Diagnostic Imaging, Dermatology, Oncology and Orthopaedics.

I had the opportunity to develop clinical skills on physical examination and identification of heart murmurs, collection of blood samples and recording of blood pressure, interpretation of thoracic radiographs, Computed Tomography (CT) scans, electrocardiograms and echocardiographic images. Moreover, I was able to gain experience in transthoracic echocardiography and transoesophageal echocardiography, under the supervision of different members of the cardiology team.

While assisting the staff members of the cardiology service, I was also able to interact with members of other departments and follow different diagnostic procedures – such as CT-scan and abdominal imaging. I managed to improve my clinical knowledge, my ability to develop differential diagnosis lists and to establish treatment strategies.

To complete my training, I also carried out six weeks of clinical rotations in Cardiology, Oncology and Neurology in the Hospital for Small Animals, University of Edinburgh, United Kingdom, from the 3rd February until the 15th of March. Additionally, I completed an externship at the Hospital Veterinário de Oeiras, in Oeiras, Portugal from the 1st of April until the 11th of May.

I INTRODUCTION

Myxomatous mitral valve disease (MMVD) is the most common cardiovascular disease reported in dogs and a high prevalence of this disease has been reported among dogs attending primary-care practices in England (Sisson et al., 1999; Mattin et al., 2015). It is characterized by progressive degenerative lesions of the left atrioventricular valve complex, including the valve annulus, leaflets, chordae tendineae and papillary muscles. This myxomatous degeneration often results in mitral regurgitation, causing an increased volume load on the left side of the heart (Kogure, 1980; Boswood et al., 2016).

The disease is known to primarily affect small breed dogs, with Cavalier King Charles spaniels being the most prevalent breed (Pedersen, Lorentzen, & Kristensen, 1999). Although the prevalence seems to be much lower in larger breeds, these dogs may also develop mitral valve disease (Mattin et al., 2015). It has also been reported that males tend to develop this disease at a younger age compared with females (Fox, 2012). Although some animals end up developing left-sided congestive heart failure, most of the dogs will remain asymptomatic throughout their lives (Borgarelli & Haggstrom, 2010).

Standard transthoracic echocardiographic examination is currently the method of choice for visualization and diagnosis of the mitral valve lesions and degree of cardiac remodelling. Nevertheless, other diagnostic tools are also recommended in order to assess the hemodynamic significance of the disease, such as thoracic radiographs and blood pressure measurements (Chetboul & Tissier, 2012; Keene et al., 2019).

Guidelines have been published, providing a form of categorization of patients according to the course of their degenerative mitral valve disease and presence of cardiac enlargement. These guidelines are commonly used as a classification method that aids clinicians in therapeutic decisions and prognosis (Keene et al., 2019)

The physiopathology of valvular degeneration in dogs is yet not fully understood (Fox, 2012). Nonetheless, neuroendocrine regulation seems to play an important role in the progression of the disease (Orton, Lacerda, & MacLea, 2012). Although many risk factors have been identified (Mattin et al., 2015) there are currently no publications regarding the possible effects that neutering status could have on the development of mitral valve disease. Thus, the aim of this study is to determine if there is, in fact, an association between the neutering status and cardiac changes secondary to mitral valve degeneration in female and male dogs.

II BIBLIOGRAPHIC REVIEW

1. MYXOMATOUS MITRAL VALVE DISEASE

1.1 - THE NORMAL MITRAL VALVE COMPLEX

The mitral valve complex includes several components: the posterior left atrial wall, the mitral valve annulus, the mitral valve leaflets, chordae tendineae, the left ventricular papillary muscles and associated left ventricular wall (Fox, 2012). During diastole, the blood in the left atrium flows through the mitral valve and into the left ventricle, while during systole, the contraction of the left ventricle allows the ejection of blood through the aorta. Normally in systole, the atrioventricular valves remain closed, allowing a direct blood flow from the ventricle into the aorta, without regurgitation (Lincoln, Lange & Yutzey, 2006; Vlaming et al., 2015).

The mitral valve comprises the anterior or septal leaflet and the posterior or parietal leaflet. These two leaflets are supported by the chordae tendineae that insert into the papillary muscles. All of these structures help prevent mitral valve prolapse and regurgitation (Lincoln et al., 2006; Fox, 2012). Normally, the mitral valve leaflets appear as thin, translucent structures, without any nodules or thickening of the valve's margins (Fox, 2012).

Chordae tendineae are fibrous chords, and can be classified as first-order chordae, which are thin and anchor the free edges of the leaflets to the papillary muscles; second-order chordae, which are larger than the previous ones, arise from the papillary muscles and insert beyond in the midventricular surface of the leaflets; and finally, the third-order chordae, that arise from the ventricular wall and insert similarly to second-order chordae. Third-order chordae tendineae are uncommonly found in dogs (François et al., 2007; Fox, 2012).

Histologically, the mitral valve has four distinct layers, from the atrial to the ventricular aspect: the atrialis, the spongiosa, the fibrosa and the ventricularis (Lincoln et al., 2006; Fox, 2012; Orton et al., 2012). The atrialis is composed of a thin layer of endothelial cells overlying elastic fibres, collagen fibres and smooth muscle cells. The spongiosa consists of loose collagen fibres and is rich in proteoglycans and glycosaminoglycans. The fibrosa is formed by densely organized collagen bundles, that help countering the tensile forces placed on the closed valve. This fibrosa layer branches off to form the central core of the chordae tendineae. The ventricularis is the thin layer on the ventricular side, similar to the atrialis, except that it does not have smooth muscle cells (Fox, 2012; Orton et al., 2012; Markby, Summers, MacRae, Del-Pozo, & Corcoran, 2017).

The cellular component of the heart valves is composed predominantly of two major cellular types: the valve endothelial cells (VEC) and the valve interstitial cells (VIC). Both these cells are believed to help maintain valve homeostasis (Aupperle & Disatian, 2012). The VECs form

a single cell layer that covers the surface of both leaflets' sides. This layer functions as a barrier between the valve leaflets and the blood (Aupperle & Disatian, 2012; Orton et al., 2012).

Valve interstitial cells are the most common cells in the heart valves and they can be found scattered throughout the atrialis, spongiosa and fibrosa layers (Liu, Joag, & Gotlieb, 2007; Markby et al., 2017). They are thought to have a major role in the maintenance of the extracellular matrix, through continuous production and degradation of the matrix components, preserving the normal valve structure and function (Aupperle & Disatian, 2012; Orton et al., 2012). Given that myxomatous mitral valve disease is primarily a dysregulation of the extracellular matrix, these cells are believed to play an important role in the pathogenesis of the disease (Orton et al., 2012). Moreover, it seems that VICs undergo a phenotypic transformation in diseased valves, which corroborates their importance in the genesis of mitral valve degeneration (Liu et al., 2007).

1.2 – MACROSCOPIC LESIONS AND CLASSIFICATION

The predominant feature of MMVD is the nodular thickening and deformation of the valve leaflets, that result in mitral insufficiency (Kogure, 1980). Lesions typically occur in the mitral or left atrioventricular valve, however, sometimes lesions can be seen in the tricuspid valve. The aortic and pulmonary valve are rarely affected. Nevertheless, lesions in the mitral valve have the greatest frequency and severity (Whitney, 1974).

Early valvular changes are mostly found on the free edge of the valve leaflet, particularly where the first-order chordae tendineae attach (Corcoran et al., 2004; Fox, 2012). The normal thin translucent leaflets become opaque and thickened. With disease progression, they begin to exhibit a more diffuse valve nodularity and deformation (Fox, 2012). In advanced cases, the chordae tendineae are also affected, with thickening and shortening of the chordae that can later result in their rupture (Detweiler, Patterson, Hubben, & Botts, 1961; Corcoran et al., 2004). The marked deformity of the valve allows the leaflets to bulge convexly towards the atrium, resulting in mitral valve prolapse (Detweiler et al., 1961; Fox, 2012).

The macroscopic lesions secondary to MMVD can be described according to the Whitney (1974) classification system:

Type I lesions: a few small oedematous nodules can be found on the free edge of the valve leaflets. Chordae tendineae are unaffected and there is no valvular incompetence during this stage.

Type II lesions: the oedematous nodules become larger and more numerous and they may exhibit a greyish-white colour. Some nodules may start to coalesce with the surrounding nodules. Chordae tendineae remain unaffected during this stage and there is no valvular incompetence.

Type III lesions: the greyish-white nodules become even larger and plaque-like elevations can also be seen. The chordae tendineae are now affected and they appear thickened and irregular

in their proximal portion, near their insertion in the valve leaflets. There can be evidence of valvular incompetence.

Type IV lesions: there are large greyish-white nodules and plaque-like elevations that result in severe distortion and thickening of the valve. The chordae tendineae appear thickened and irregular, and some may even be ruptured. Most cases present valvular incompetence.

These grades are strongly associated with advancing age and intensity of cardiac murmurs (Han, Black, Culshaw, French, & Corcoran, 2010).

1.3 – HISTOPATHOLOGIC FEATURES

Histopathologic changes in MMVD assume a focal distribution (Han et al., 2008). As expected, changes occur mainly in the free edge of the leaflets, although some changes can also be seen towards the midzone. The base typically remains unaffected. Both the anterior and posterior leaflets appear to be altered. However, the posterior leaflet is usually slightly thicker than the anterior one. (Han et al., 2010; Markby et al., 2017).

The most prominent microscopic feature in myxomatous degeneration is the destruction of collagen bundles and deposition of glycosaminoglycans (Kogure, 1980). The connective tissue of the fibrosa layer becomes markedly disorganized, with reduction of the collagen density and alterations in fibril alignment. This decrease in collagen seems to gradually progress with the disease (Han et al., 2010). There is also a progressive expansion of the spongiosa, with accumulation of glycosaminoglycans and proliferation of oedematous ground substance within the layer. The expansion of the spongiosa eventually results in the thickness of the valve (Han et al., 2010; Fox, 2012).

The lesions assume a patchy distribution and, in more advanced cases, there is a loss of distinction between the fibrosa and spongiosa layers (Corcoran et al., 2004; Fox, 2012). Myxomatous areas also have fewer cells than normal valve tissue. However, cell numbers seem to remain constant throughout the disease progression, while the remaining cells seem to become more elongated (Han et al., 2010). Myxomatous degeneration can also affect chordae tendineae, which may lead to chordal rupture (Corcoran et al., 2004; Fox, 2012).

Valvular interstitial cells are believed to play an important role in the pathophysiology of MMVD (Han et al., 2008). VICs exist in their quiescent form in the adult valve and are believed to undergo a phenotypic transformation and become activated in response to valve injury and disease (Liu et al., 2007; Markby et al., 2017). It does seem that quiescent cells predominate in the mitral valves of clinically normal dogs, while valves with myxomatous degeneration suffer an increase in the activated VICs population (Han et al., 2008). Activated cells are involved in extracellular remodelling, and they can be found among the areas of loose collagen bundles. The activation of quiescent VICs is associated with an increase in secretion of extracellular matrix. It is believed that this phenotypic alteration accounts for the alterations in the extracellular matrix that are found in MMVD (Han et al., 2008; Markby et al., 2017).

Valve leaflets alterations also include endothelial damage (Fox, 2012). Scanning electron microscopy has revealed areas of endothelial loss and increase of surface microappendages. These areas of endothelial injury seem to be more prominent at the valve's free edge, both on the ventricular and atrial side. Platelets have also been found adhered to areas of endothelial damage (Corcoran et al., 2004).

It has been speculated that platelets could adhere to the damaged endothelium in affected valves, and release a serotonin signal which could potentially lead to the activation of the quiescent VICs (Han et al., 2008). Indeed, *in vitro* models have shown that VICs can migrate and proliferate in response to endothelial injury. (Lester, Damji, Tanaka, & Gedeon, 1992). Furthermore, adhesion molecules are upregulated in MMVD. Injured endothelial cells can express these adhesion molecules, which might facilitate platelet adhesion (Oyama & Chittur, 2006). These findings seem to support the theory that serotonin release in response to a primary injury of unknown aetiology might act as a perpetuating mechanism for MMVD (Oyama & Levy, 2010; Orton et al., 2012). Nevertheless, more studies are needed to determine the primary cause of this valve injury.

1.4 – MITRAL REGURGITATION AND CARDIAC REMODELLING

The degenerative changes that occur in the mitral valve are responsible for mitral regurgitation, which can lead to congestive heart failure (Richards, Farrar, Kornreich, Moise, & Butcher, 2012). The valve becomes weakened by the degeneration of the collagen bundles, resulting in mechanical failure of the valve (Kogure, 1980; Markby et al., 2017). Additionally, chordal elongation and rupture also contribute to valvular insufficiency (Fox, 2012).

The deformation of the valve structure that occurs with MMVD, combined with the elongation of the chordae tendineae, contribute to reduced coaptation, which in turn results in mitral regurgitation (Richards et al., 2012). Regurgitation volume is influenced by the severity of the valve damage, the integrity of the chordae tendineae, and the degree of left atrial dilation, annular dilation and ventricular dilation (Sisson, Kvart, & Darke, 1999).

Valvular regurgitation can lead to left ventricular volume overload, inducing ventricular remodelling with eccentric hypertrophy (Keene et al., 2019). In eccentric hypertrophy, the left ventricular lumen appears dilated, while the left ventricular free wall is either normal or slightly thickened (Sisson, Kvart, & Darke, 1999). This volume overload contributes to the increase in cardiomyocyte length. Remodelling of the cardiomyocytes can also result in left atrial dilation and this can eventually culminate in left-sided congestive heart failure (Lord, Hansson, Kvart, & Haggstrom, 2010).

1.5 – CARDIOVASCULAR SEQUALAE SECONDARY TO MYXOMATOUS MITRAL VALVE DISEASE

Firstly, the most important consequence of MMVD is heart failure. Heart failure can be described as a clinical syndrome that can be caused by multiple heart diseases, such as MMVD (Keene et al., 2019). When there is a sufficient rise in the left atrial pressure, pulmonary congestion develops, accompanied with left-sided congestive heart failure (Sisson et al., 1999). Impaired cardiac function can result in increased venous and capillary pressures, which cause congestion and oedema (Hamlin, 1999).

MMVD is also an important cause of pulmonary hypertension (Kellihan & Stepien, 2012). A previous study with 54 dogs reported that 41% of cases of pulmonary hypertension were due to MMVD (Pyle, Abbott, & Maclean, 2004). An increase in left atrial pressure is responsible for the development of pulmonary hypertension, and pulmonary hypertension is in the continuum of progression of heart disease to heart failure (Stepien, 2009; Kellihan & Stepien, 2012).

The severity of pulmonary hypertension increases with the progression of MMVD. In more advanced cases the increased pulmonary pressure may induce right ventricular hypertrophy and right atrial dilation, culminating in right-sided heart failure (Pyle et al., 2004; Serres et al., 2006; Kellihan & Stepien, 2012). Nevertheless, mild pulmonary hypertension is identified in most dogs with severe MMVD (Serres et al., 2006). Echocardiographic imaging is the most common, non-invasive method used to diagnose pulmonary hypertension (Kellihan & Stepien, 2012).

It has been well described that MMVD can affect chordae tendineae and, in more advanced cases, can lead to chordal rupture (Whitney, 1974). A previous study reported that from a population of 114 dogs with MMVD, 16% presented with chordal rupture, and 90% of the dogs with ruptured chordae had severe regurgitation jets assessed by colour Doppler echocardiography (François et al., 2007). Rupture most commonly affects first-order chordae and they usually occur in the proximal third of the chordae, close to their insertion to the valve's leaflets (Fox, 2012). Clinical signs associated with the rupture of first-order chordae are usually more severe, particularly with the first-order chordae of the anterior mitral valve leaflet. Rupture of second or third-order chordae may result in minimal or no clinical signs (Sisson et al., 1999). Chordal rupture can lead to acute heart failure with associated pulmonary oedema and respiratory distress (Yun, Niczyporuk, Sarris, Fann, & Miller, 1991; Sisson et al., 1999; François et al., 2007). Nevertheless, chordal rupture can also be identified in asymptomatic patients with MMVD through echocardiographic examination. Some of these dogs may even show no signs of cardiac enlargement, despite their marked mitral valve regurgitation (François et al., 2007).

Lastly, left atrial endocardial tear is another possible, though uncommon, complication of MMVD (Sisson et al., 1999). The high-velocity jets of mitral regurgitation can sometimes traumatize the left atrial endocardium, inflicting focal endocardial lesions, which can eventually

perforate (Fox, 2012). This complication seems to be more prevalent in male dogs (Buchanan, 1972). Atrial tears can range from non-perforating atrial tears to perforated left atrium with hemopericardium. Non-perforating atrial tears seem to be the most prevalent type (Buchanan, 1972; Fox, 2012).

1.6 – ACTIVATION OF NEUROHORMONAL PATHWAYS AND HEART FAILURE

Heart failure is the outcome of a cascade of events that involves activation of the sympathetic system and of the renin-angiotensin-aldosterone system (RAAS) (Hasenfu, 1998). In MMVD, mitral regurgitation often leads to a decrease in cardiac output. Decreased cardiac output leads to a reduction in systemic arterial pressure. This reduction stimulates the baroreceptors located in the aorta and carotid sinus, which in turn promote generalized sympathetic stimulation (Hamlin, 1999; Sisson, 2004). The elevated sympathetic system increases heart rate and promotes constriction of arterioles and veins (Hamlin, 1999).

The reduction in cardiac output also leads to a reduction in the renal blood flow and stimulation of the kidney's juxtaglomerular apparatus. This stimulation promotes the activation of RAAS via the release of renin. Activation of RAAS culminates with the conversion of angiotensin II, which is responsible for multiple events, such as: the constriction of arteries, arterioles and veins; the release of the antidiuretic hormone vasopressin; the increase of water consumption and production of aldosterone (Hamlin, 1999). Vasopressin and aldosterone result in sodium and water retention, leading to the development of oedema (Riegger & Liebau, 1982; Hamlin, 1999).

Elevation of angiotensin II and sympathetic system activation are important in the restoration of arterial blood pressure in the early stages of the disease, but heightened neurohormonal activity may eventually lead to heart failure (Cant et al., 2008). Venous constriction helps to increase the venous return or preload, increasing cardiac output, but the resulting high venous and capillary pressures can culminate in the development of congestion. Angiotensin II and aldosterone induce detrimental ventricular remodelling processes, that further accelerates clinical deterioration (Sisson, 2004). Vasopressin and aldosterone also contribute to the development of ascites and pulmonary oedema (Hamlin, 1999).

In response to the increasing effects of the RAAS in heart diseases, there is an increased production of natriuretic peptides. Natriuretic peptides are produced in response to myocardial overload and they antagonize RAAS' effects: by promoting natriuresis, diuresis, blood flow in the kidneys and vasodilation; and by increasing the heart's diastolic function (Lima & Ferreira, 2017). Natriuretic peptides are hormones that are synthesized essentially by the cardiomyocytes in response to cardiac wall stretch. These include the atrial natriuretic peptide (ANP) and the brain natriuretic peptide (BNP) (Biondo et al., 2003).

ANP and BNP are produced as peptide sequences, pro-ANP and pro-BNP, which are stored in membrane-bound granules. Pro-ANP is produced in the atria, while pro-BNP is mainly

formed in the ventricles, but can also be produced in the atria. (Sisson, 2004; Chetboul et al., 2009). These are later cleaved into the circulating biologically active forms, ANP and BNP, and into the inactive ones, the amino-terminal fragments, also termed NT-proANP and NT-proBNP. Both active and inactive molecules are released into the circulation. A sudden rise in ANP and BNP plasma levels occurs secondary to their release from the storage granules, in response to cardiac wall stress (Sisson, 2004). ANP (and NT-proANP) increases secondary to atrial wall stress, while BNP's (and NT-proBNP's) plasma levels rise chiefly due to ventricular dysfunction and dilation (Haggstrom et al., 2000). A previous study demonstrated that ANP and BNP's plasma levels were higher in dogs with experimental mitral regurgitation and also that plasma levels were higher in dogs with heart failure than in dogs with subclinical disease (Asano, Masuda, Okumura, Kadosawa, & Fujinaga, 1999). Thus, natriuretic peptides have gained importance as cardiac biomarkers, aiding both in the diagnosis and monitoring of heart diseases (Lima & Ferreira, 2017).

1.7 – CLASSIFICATION OF HEART DISEASE AND HEART FAILURE

The American College of Veterinary Internal Medicine (ACVIM) adapted the American Heart Association classification system for the treatment of heart disease and failure in humans to canine MMVD (Keene et al., 2019). In this statement, they propose the following classification system:

Stage A: dogs at high-risk of developing MMVD - like Cavalier King Charles spaniels (CKCS) and other predisposed breeds - that still have not developed any cardiac remodelling or mitral regurgitation;

Stage B1: asymptomatic dogs with heart disease that still present no echocardiographic or radiographic evidence of cardiac remodelling, and also the ones who present cardiac remodelling, but still do not meet the criteria outlined below;

Stage B2: asymptomatic patients that have severe hemodynamic mitral regurgitation, which can be evidenced by echocardiographic and radiographic findings of left-sided heart enlargement that meet the following criteria:

1. Murmur intensity III/VI or bigger;
2. Echocardiographic left atrial dimension to the aortic root dimension (LA:Ao) ratio ≥ 1.6 , which should be measured in the right-sided short axis view in early diastole;
3. Left ventricular internal diameter in early diastole (LVIDd) ≥ 1.7 , which is normalized for body weight;
4. Radiographic vertebral heart score ≥ 10.5 ;

The presented criteria were elaborated to help clinicians on the identification of dogs that should start medical treatment in order to delay the onset of heart failure;

Stage C: dogs with past or current clinical signs of congestive heart failure. This stage can be further differentiated between dogs with acute heart failure that require hospital care and dogs with heart failure that can be managed as outpatients;

Stage D: patients with heart failure refractory to standard treatment. As with stage C, this stage can be further differentiated between dogs in need of hospital care and dogs that can be treated on an outpatient basis.

2. SIGNALMENT

Myxomatous mitral valve disease is the most common cardiovascular disease found in the canine population, representing 75% of all cardiovascular diseases in this species (Detweiler & Patterson, 1965). It is also the main cause of left apical systolic murmurs in small-breed dogs (Serfass et al., 2006).

It has been well established that the prevalence and severity of the disease increase with age (Pedersen et al., 1999; Pedersen & Haggstrom, 2000). MMVD is rarely found in dogs less than 5 years of age (Whitney, 1974), except in Cavalier King Charles spaniels (CKCS), in which the disease can appear at younger ages (Chetboul et al., 2004). Indeed CKCS have a much higher predisposition to MMVD compared with other breeds and MMVD seems to have a polygenic inheritance in this breed (Swenson, Haggstrom, Kvart, & Juneja, 1996; Pedersen et al., 1999; Serfass et al., 2006). In one study, that included a population of 451 CKCS, the prevalence of the disease reached 100% in dogs over 11 years of age (Chetboul et al., 2004). Hence, CKCS are considered to be particularly at risk of developing MMVD (Serfass et al., 2006).

Other breeds also seem to be predisposed, such as Dachshunds, miniature and toy Poodles, Yorkshire terriers, Chihuahuas and Shih Tzus (Serfass et al., 2006; Borgarelli et al., 2012; Mattin et al., 2015; Keene et al., 2019). The disease also seems to be inherited in Dachshunds (Olsen, Fredholm, & Pedersen, 1999). Overall, MMVD affects primarily small-breed dogs and less commonly larger breeds. German Shepherd dogs seem to be over-represented among large-breeds (Borgarelli et al., 2004; Borgarelli et al., 2012).

Even though both genders may develop MMVD, male dogs seem to develop the disease at younger ages, which means that at a given age the prevalence is higher in males than in females (Egenvall, Bonnett, & Haggstrom, 2006; Ljungvall & Haggstrom, 2017). Moreover, a previous study that analysed the prevalence of MMVD in dogs attending primary-care practices in England reported that MMVD was more prevalent in dogs compared to bitches (Mattin et al., 2015).

3. HISTORY, CLINICAL SIGNS AND PHYSICAL EXAMINATION

Mitral regurgitation results in a left-apical systolic murmur, and this is the most important clinical manifestation in dogs with MMVD (Haggstrom, Kvart, & Hansson, 1995; Serfass et al., 2006;

Borgarelli et al., 2012). The clinician can suspect MMVD when this auscultatory finding is found in a dog with typical signalment (Borgarelli & Haggstrom, 2010). The intensity of the heart murmur seems to increase with the severity of the disease and with the age of the patient (Haggstrom et al., 1995; Serfass et al., 2006). However, large breed dogs affected with MMVD seem to have less intense murmurs compared with small breed dogs (Borgarelli et al., 2004). The clinical presentation of dogs with MMVD can be rather variable. Some patients may remain asymptomatic throughout their lives, while others may develop signs of pulmonary oedema (Borgarelli & Haggstrom, 2010). Patients with MMVD may also exhibit cough (Borgarelli et al., 2012). Cough has been thought to be a sign of developing congestive heart failure in dogs. However, patients with pulmonary oedema should have a significant amount of fluid flooding the upper airways in order to develop a cough, which is generally described as a moist cough (Ware & Bonagura, 1999; Ferasin, Crews, Biller, Lamb, & Borgarelli, 2013). Therefore, coughing is now believed to be primarily caused by cardiomegaly and, particularly, left atrial enlargement. It is thought that left atrial enlargement may cause mechanical compression of both the trachea and mainstem bronchi, leading to the stimulation of cough receptors (Ferasin et al., 2013; Ferasin & Linney, 2019). Coughing dogs with MMVD can show radiographic signs of compression of the left mainstem bronchus by the dilated left atrium, which is consistent with the previous statement. Nevertheless, it is important to note that old, small-breed dogs, which are more commonly affected by MMVD are also predisposed to respiratory disorders that may lead to coughing, such as chronic bronchitis and tracheal collapse. Thus, in some cases, coughing may be of both cardiac and respiratory origin (Guglielmini, Diana, Pietra, Di Tommaso, & Cipone, 2009).

Patients can also present with a history of syncope and progressive exercise intolerance, especially when left ventricular output is impaired. When patients progress to left-sided congestive heart failure, they start exhibiting clinical signs of respiratory distress due to pulmonary oedema, such as dyspnoea and tachypnoea (Armstrong, Terrance, Stopps, Ford, & De Bold, 1986; Sisson et al., 1999; Kellihan & Stepien, 2012). A previous study characterized the sleeping respiratory rates of 190 dogs with subclinical left-sided heart disease. The results of this study suggest that in patients with subclinical heart disease, their sleeping respiratory rate should be equal or lower than 25 breaths/minute. A persistent sleeping respiratory rate of 30 breaths/minute or higher may indicate that the patient is progressing to left-sided heart failure and further investigations should be pursued. The authors recommend the use of this parameter as a means of helping owners to monitor patients at home (Ohad, Rishniw, Ljungvall, Porciello, & Haggstrom, 2013). When patients develop right-sided CHF secondary to pulmonary hypertension, they can also exhibit ascites and pleural effusion (Chetboul et al., 2009).

A previous study reported that several dogs without an audible murmur had mild mitral regurgitation secondary to MMVD, assessed by echocardiographic examination. This is

probably because minimal leakages may not be capable of inducing audible murmurs. Therefore, it is important to point out that the lack of an audible murmur cannot rule out mild mitral regurgitation (Ljungvall et al., 2009). Furthermore, these results seem to be in agreement with a previous study, which suggests that echocardiography is a more sensitive method of diagnosing dogs with very mild MMVD (Borgarelli et al., 2012).

4. DIAGNOSTIC TESTING

4.1– CARDIAC BIOMARKERS

A biological marker, or biomarker, can be described as “a characteristic that is objectively measured and evaluated as an indicator of normal biological processes, pathogenic processes, or pharmacologic responses to a therapeutic intervention” (Atkinson et al., 2001, p. 91). Biomarkers can then be used as diagnostic tools for identification of disease processes, as a mean to determine disease extension, as an indicator of treatment response and as a predictor of disease prognosis (Atkinson et al., 2001). Although cardiac biomarkers have not yet been included in the general veterinary biochemical profile, along with renal and hepatic biomarkers, they are gaining importance in the clinical work-up in small animal practice (Langhorn & Willesen, 2016). Presently, in veterinary medicine, the most reliable biomarkers for cardiac diseases are cardiac troponin I (cTnI) and amino-terminal brain natriuretic peptide (NT-proBNP) (Baisan, De Rosa, Di Loria, Vulpe, & Piantedosi, 2016).

Troponin can be found in the cardiac muscle cells – the cardiomyocytes. It mediates the interaction between the actin and myosin filaments within the sarcomeres, regulating cardiac muscle contraction, through the presence of calcium. Troponin consists of three subunits: troponin T, troponin I and troponin C. Cardiac troponin C has a skeletal isoform that is completely homologous to it, which is why this subunit cannot be used as a cardiac biomarker. Furthermore, troponin T is considered less sensitive than troponin I and is only released in more severe cardiac injuries. Hence, troponin I is the most used cardiac troponin in the veterinary field (Langhorn & Willesen, 2016).

Given that troponins are exclusively found intracellularly, their presence in circulation only occurs when there is cardiomyocyte destruction and membrane rupture, resulting in a quick rise in the serum troponin levels. The continuous breakdown of the contractile apparatus will culminate with a sustained increase of troponin concentrations that can last for days, allowing its measurement (Baisan et al., 2016; Langhorn & Willesen, 2016).

This biomarker is a very sensitive tool in the detection of acute myocardial injury, although it is not specific for any of the possible underlying causes. After myocardial injury, cardiac troponin's serum concentration increases in 3 to 8 hours and reaches a peak concentration in 12 to 24 hours. Most of the troponin in the cell is bound to its contractile apparatus, also known

as the structural pool, while a smaller portion of troponin is found free in the cytosol, which constitutes the cytosolic pool. When cardiomyocyte injury occurs, the cytosolic pool is quickly released into circulation, which results in a rapid rise in troponin levels. On the other hand, the structural pool is released into circulation as the contractile apparatus is damaged, resulting in a much slower release. Troponin levels can then remain elevated for days to weeks following the initial injury, which provides a good method for the diagnosis of myocardial damage (Langhorn & Willesen, 2016).

On the other hand, patients with mild cardiac disease often have normal cTnI concentrations (Oyama, 2013). In fact, in dogs with MMVD, the use of high sensitivity assays is needed in order to detect the low cTnI levels. Nevertheless, it has been shown that circulating cTnI concentrations increase with the severity of MMVD. It was hypothesized that this increase was caused by a continuous release of cTnI secondary to the ongoing cardiac remodelling, which suggests that cTnI analysis may provide a better awareness of the degree of remodelling in dogs with MMVD (Ljungvall et al., 2010). Another study showed that high cTnI concentrations are associated with lower survival time, indicating that this diagnostic method could potentially be used as a prognostic tool in MMVD (Hezzell et al., 2012).

From another side, natriuretic peptides have recently gained importance as cardiac biomarkers (Lima & Ferreira, 2017). In veterinary medicine, the NT-proBNP is the natriuretic peptide most commonly used to evaluate the presence of heart disease. BNP is not useful as a biomarker because it has a very short half-life (about 90 seconds). On the other hand, NT-proBNP has a longer half-life, of approximately 120 minutes, and also seems to be more stable during sample collection (Lima & Ferreira, 2017).

Increased plasma levels of natriuretic peptides are found in patients with heart disease (Haggstrom et al., 2000). Indeed, it has been shown that in dogs with signs of respiratory distress and cough, NT-proBNP measurements help determine whether those signs are caused by a primary pulmonary disease or whether they are due to congestive heart failure (Fine, Declue, & Reinero, 2008). These findings suggest that NT-proBNP is a good diagnostic tool to consider in dogs with respiratory signs when routine diagnostic tests are unclear (Oyama et al., 2013). The consensus statement issued by the ACVIM recommends the use of NT-proBNP in all symptomatic dogs, along with other diagnostic tests, in order to determine whether or not these signs are caused by heart failure (Keene et al., 2019).

The usefulness of NT-proBNP measurements in the prediction of heart failure onset in dogs with MMVD has been reported. In a former study, 55 dogs with preclinical MMVD were monitored for 12 months, after which it was detected that the NT-proBNP concentrations were significantly higher in dogs that developed heart failure, while dogs that remained preclinical presented lower concentrations (Chetboul et al., 2009). Another study with 39 dogs with mitral regurgitation attributed to MMVD stated that dogs with severe mitral regurgitation had higher NT-proBNP levels than dogs with less severe mitral regurgitation (Tarnow et al., 2009). Both

these studies show that NT-proBNP can be used in the detection of worsening preclinical MMVD. In fact, some authors recommend the use of NT-proBNP in asymptomatic dogs with MMVD with evidence of cardiac enlargement on echocardiography or radiography, as a means to determine the likelihood of development of heart failure (Oyama et al., 2013).

Specific guidelines regarding the use of cTnI and NT-proBNP in the cardiac workup are still not available (Oyama, 2013). It is important to attain that the measurement of these biomarkers is not necessary to achieve a diagnosis of MMVD. In comparison, the presence of a left-apical systolic heart murmur is a more reliable sign of this disease (Oyama et al., 2013; Baisan et al., 2016).

4.2– ECHOCARDIOGRAPHY

Echocardiography is a non-invasive diagnostic ultrasound exam that uses sound waves that are sent from a transducer and reflected from soft tissue structures, allowing the visualization of the ventricles and atria, the aorta and pulmonary artery, the auricular appendages and all of the cardiac valves. Furthermore, this diagnostic method grants an assessment of valvular lesions, cardiac chamber dimensions and cardiac function, and an evaluation of blood flow and myocardial motion (Boon, 2011).

There are several known imaging ultrasound modes as will be further explained:

2D echocardiography

Two-dimensional echocardiography produces an image of the heart that has depth and width, resulting in a two-dimensional image. When the sound waves are uninterruptedly fired and received from the transducer, they generate multiple two-dimensional images, originating a real-time moving image of the heart – also called B-Mode ultrasound (Boon, 2011). This provides an observation of all cardiac structures and possible lesions, abnormal cardiac chamber dimensions, anomalous cardiac wall motion and presence of pleural and pericardial effusions (Fuentes, 2015). In MMVD patients, 2D echocardiography allows the identification of valvular lesions, mitral valve prolapse and rupture of the chordae tendineae. Furthermore, when mitral regurgitation is significant enough to cause volume overload, we may visualize left atrial enlargement and left atrial rupture, an uncommon but possible complication of MMVD that can also result in pericardial effusion (Chetboul & Tissier, 2012).

Different imaging planes or views can be obtained with 2D echocardiography and the names of the planes are related to their orientation towards the left side of the heart. Therefore, a plane that transects the left ventricle parallel to the long axis of the heart is called a long axis plane or view. In contrast, a plane that transects the left ventricle perpendicular to the long axis of the heart is known as a short axis view (Thomas et al., 1994).

Right parasternal long axis four-chamber view

The right parasternal long axis four-chamber view is usually the first image to be obtained in the echocardiographic examination (Thomas et al., 1994). This view allows good visualization of the four heart chambers and both the tricuspid and mitral valve. The four chamber view also allows the determination of the left atrium maximal dimension by drawing a line that divides the left atrium into two identical halves, parallel to the mitral valve annulus (Figure 1A) (Boon, 2011).

Right parasternal long axis left ventricular outflow view

This second view is usually obtained by doing a slight clockwise rotation of the transducer from the four-chamber view (Thomas et al., 1994). This will reveal the aorta, aortic valve and left ventricular outflow tract, while the left atrium can be seen below the aorta, on the right side of the image (Figure 1B). The right atrium and tricuspid valve can also be seen in this view, but the four-chamber view allows a better assessment of these structures. This view is usually used to determine the aortic root dimension. This dimension is obtained by drawing a line delineating the aortic annulus (Boon, 2011).

Figure 1. Right parasternal long axis four-chamber view (A) and left ventricular outflow view (B). Courtesy of Elizabeth Bode, University of Liverpool.



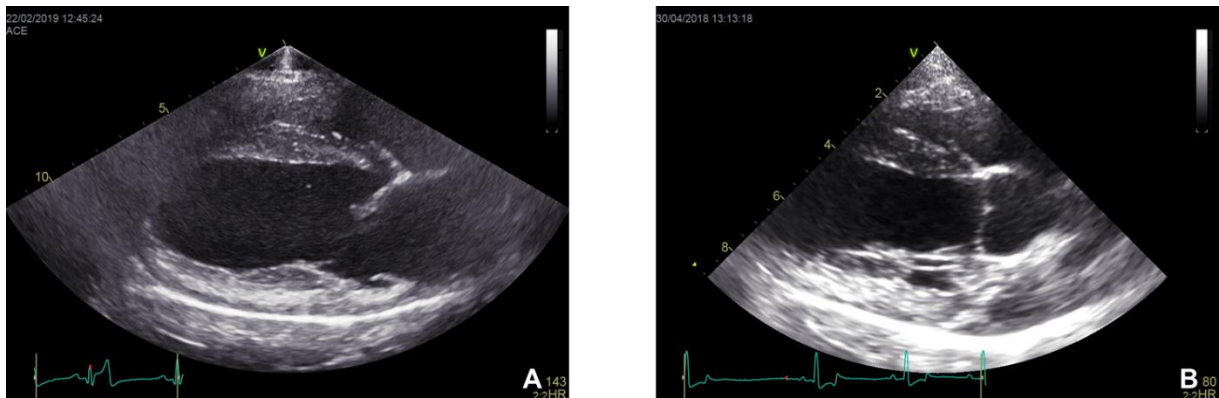

Right parasternal short axis left ventricle views

On these views, the right ventricle appears at the top of the image, while the left ventricle appears at the bottom, below the interventricular septum (Figure 2A) (Boon, 2011). These planes can be obtained by doing a 90° clockwise rotation of the transducer from the long axis views. The ventricles should be visualized through different planes, namely at the level of the mitral valve, chordae tendineae, papillary muscles and of the left ventricular apex (Thomas et al., 1994).

Right parasternal short axis view of the heart base

At the level of the heart base, we can acquire two different planes: the aorta and left atrium view (Figure 2B) and the pulmonary artery view (Figure 2C). In the aortic view, the aorta and its three cusps are seen as a circle in the middle of the image, creating the “Mercedes sign”. This is the most commonly used view to assess the left atrial dimension to the aortic root diameter (LA:Ao). To measure this ratio, the frame just after the aortic valve closure is selected, and both the aortic and left atrial diameter are measured. With the pulmonary artery view, the pulmonary artery can be visualized in its length. (Boon, 2011).

Figure 2. Right parasternal short axis left ventricle view at the level of the papillary muscles (A), heart base aorta and left atrium view (B) and heart base pulmonary artery view (C). Courtesy of Elizabeth Bode, University of Liverpool.



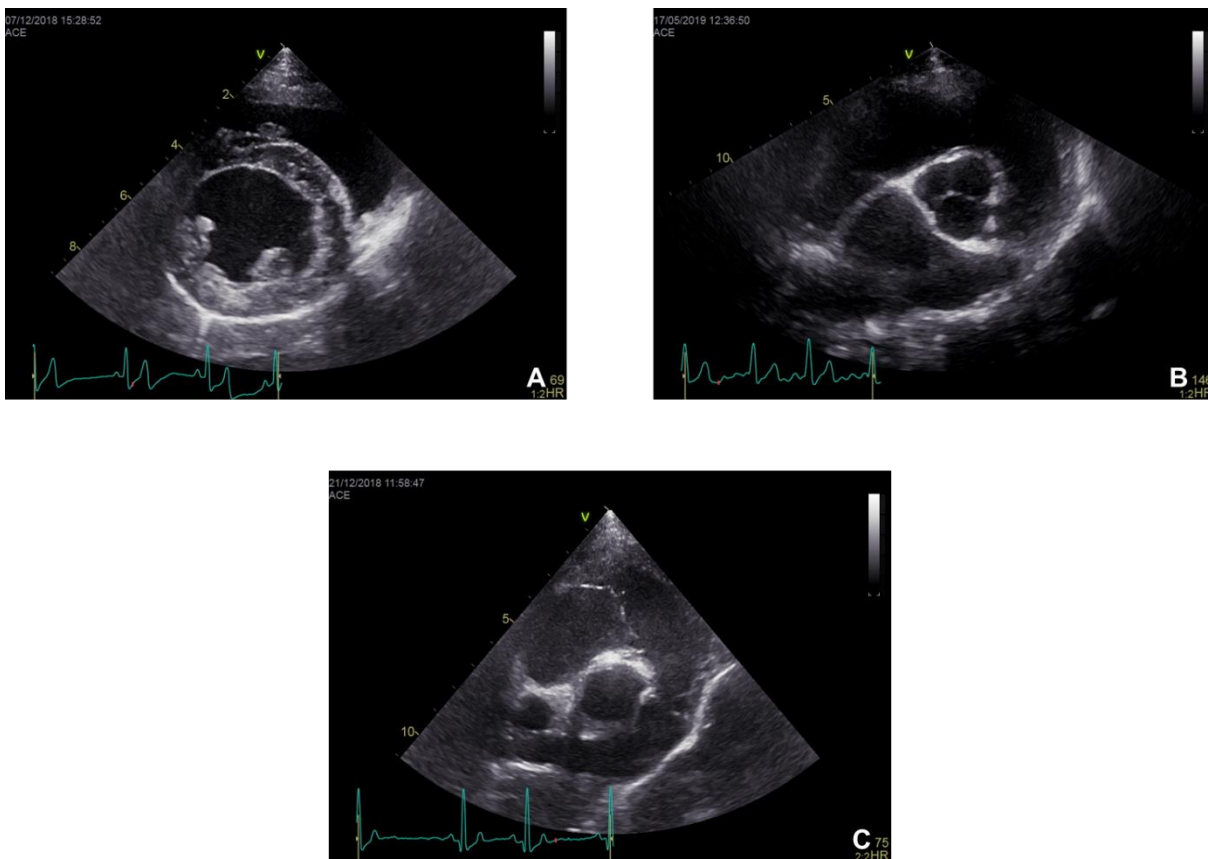

Left parasternal five-chamber and four-chamber views

On both the five-chamber (Figure 3A) and four-chamber (Figure 3B) views the ventricles are seen on top of the image, while the atria appear at the bottom, with the tricuspid and mitral valve. On the five-chamber view, the aorta can also be visualized in its length, descending between the two atria (Boon, 2011).

Figure 3. Left parasternal five-chamber (A) and four chamber view (B). Courtesy of Elizabeth Bode, University of Liverpool.



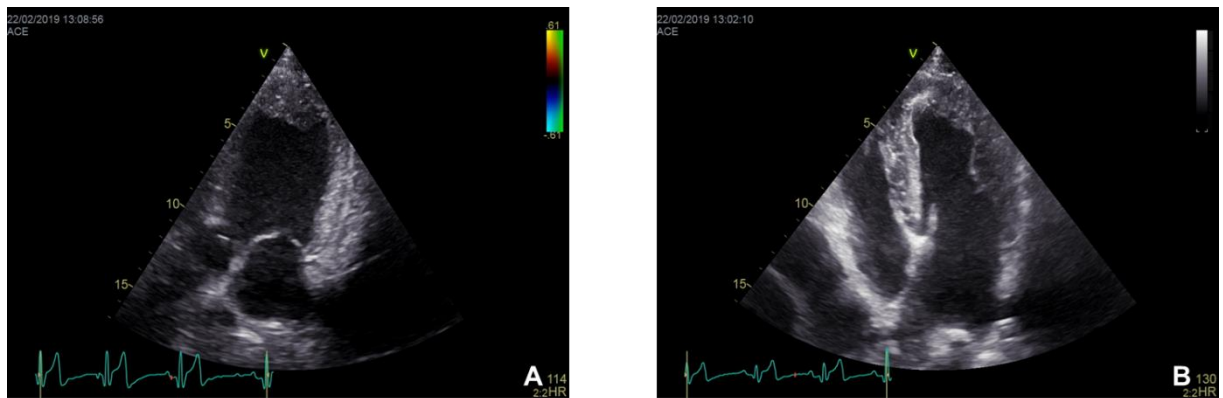

M-mode echocardiography

M-mode echocardiography, also known as motion mode, displays the cardiac structures in a one-dimensional image. In order to create a M-mode image, we select one of the sound beams used to generate a two-dimensional image, so that only the structures struck by that one sound beam are seen. The image has the right ventricle at the top, followed by the interventricular septum, the left ventricular chamber and the left ventricular free wall at the bottom (Figure 4) (Boon, 2011).

Figure 4. Left ventricular M-mode image. Courtesy of Elizabeth Bode, University of Liverpool.



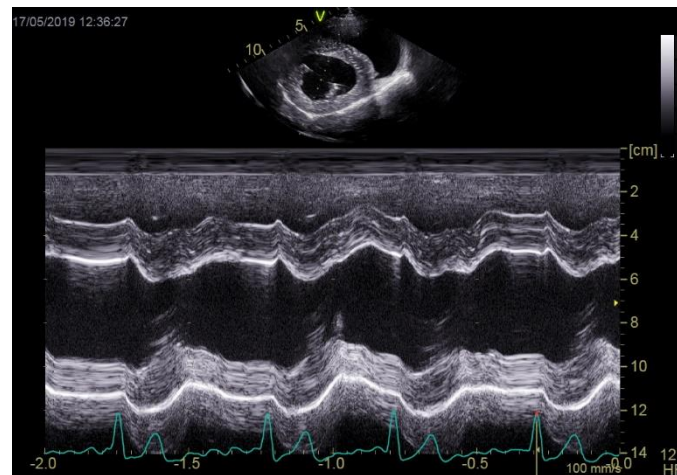

The resulting image appears as a distance-time graph, in which the vertical axis represents depth and time is seen along the horizontal axis. This mode is commonly used for measuring chamber dimensions and detecting slight changes in wall and valve motion. M-mode is mostly used for accurate assessment of size and function at the level of the left ventricle, mitral valve and aortic root (Boon, 2011; Fuentes, 2015).

To achieve genuine measurements using M-mode, the cursor must be perpendicular to the cardiac structures measured. In M-mode, we can visualize the movement of the interventricular septum and the left ventricular free wall through the cardiac cycles; in systole, the interventricular septum and the left ventricular free wall move towards each other, while in diastole they move away from one another (Madron, 2016b). In dogs, left ventricular M-mode can be obtained from the right parasternal long axis left ventricular outflow view (Figure 1B) or from the right parasternal short axis view (Figure 2A). In the right parasternal long axis left ventricular outflow view, the M-mode cursor is placed perpendicular to the interventricular septum and left the ventricular free wall, between the tips of the mitral valve leaflets and the left ventricular papillary muscles. Alternatively, when the right parasternal short axis view is used, the cursor is positioned over the interventricular septum and the free wall at the level of the chordae tendineae, bisecting the left ventricle in two identical halves (Boon, 2011). Both these views allow the measurement of two important parameters: the left ventricular internal diameter at end diastole (LVIDd) and the left ventricular internal diameter at end systole (LVIDs) (Madron, 2016b).

LVIDd reflects the maximal ventricular filling when the heart is relaxed and is used to determine whether there is left ventricular volume overload. On the other hand, LVIDs reflects the heart's systolic function (Boon, 2011). A previous study reported that both LVIDd and LVIDs increase in MMVD prior to the development of left-sided heart failure, suggesting progression to myocardial failure before the onset of heart failure (Lord et al., 2010). Both these measurements are made from the top of the endocardial surface of the interventricular septum to the top of the left ventricular free wall.

Another important parameter that is obtained with M-mode is Fractional Shortening (FS), which is a measurement of left ventricular function. FS is calculated with the mathematical formula $FS = \frac{LVIDd - LVIDs}{LVIDd} \times 100$, in which the percentage obtained represents the change in left ventricular size between its filling and emptying (Boon, 2011). FS often increases with mitral regurgitation due to increased left ventricular emptying during systole. This is related to the fact that in MMVD there is lower afterload as part of the left ventricular stroke volume goes to the left atrium before the opening of the aortic valve (Madron, 2016a).

Electrocardiography should be used for measuring purposes, to assure the reliability of the results and to guarantee consistency between different operators (Boon, 2011). The American Society of Echocardiography (ASE) has issued recommendations for M-mode measurements in human patients and the same guidelines are used for veterinary medicine (Sahn, DeMaria, Kisslo, & Weyman, 1978; Boon, 2011). The ASE recommends that LVIDd should be measured at the beginning of the QRS complex, which corresponds to the maximal ventricular filling after atrial contraction. On the other hand, LVIDs should be measured at the nadir of interventricular septal motion (Sahn et al., 1978; Madron, 2016b). Different dog breeds can differ a lot in

weight, which is why these parameters should take into account body weight (Cornell et al., 2004).

Doppler echocardiography

Doppler echocardiography analyses the direction, velocity and timing of blood flow and myocardial motion based on the Doppler effect. The Doppler effect is known as the change in frequency, in this case of a sound wave, in relation to a target. When both the source of the sound wave and the target are stationary, the frequency of the transmitted and reflected sound waves is the same. When the target is moving towards the source it reflects an increased number of sound waves, so the frequency of the reflected sound waves will be superior to the frequency of the transmitted waves. On the contrary, when the target moves away from the source, it will reflect fewer sound waves, so that the frequency of the reflected wave will be inferior (Boon, 2011). This change in frequency that occurs when a sound wave hits a moving target is known as Doppler shift and is proportional to the speed at which the target is moving. This helps to determine the velocity of the target, which in echocardiography represents the blood cells, if the frequency of the transmitted wave and the reflected wave is known (Fuentes, 2015; Madron, 2016c).

Doppler examination studies the characteristics of the intracardiac blood flows and detects the presence of abnormal flows. An abnormal direction of blood flow is usually associated with valvular insufficiency, while abnormal flow velocities result from abnormal chamber pressure (Fuentes, 2015). There are different types of Doppler echocardiography as will be further discussed (Madron, 2016c).

Pulsed wave Doppler examines blood flows at very specific sites (Boon, 2011). In Pulsed wave Doppler the sound beams are sent as pulses of waves while the transducer acts as a transmitter or a receiver at different times. The main limitation of this Doppler mode is the fact that it cannot accurately determine the maximal velocity of the blood flow (Fuentes, 2015).

Continuous wave Doppler analyses the blood flow all along the sound beam (Boon, 2011). In this Doppler mode, the transducer receives and transmits sound waves at the same time. This allows the detection of higher velocity values (Fuentes, 2015). However, Continuous wave Doppler cannot localize the exact origin of the blood flow (Madron, 2016c).

Colour flow Doppler is a form of Pulsed wave Doppler in which the blood flow is visible in colour on 2D images. It uses a colour code for different flow velocities and directions; when the flow moves towards the transducer it appears in red, while if the flow moves away from the transducer it appears in blue. Colour flow Doppler can detect the presence of turbulent flow, which can be secondary to valvular insufficiency, in which the flow is displayed as a mosaic of colours that ranges between the red and blue spectrum (Boon, 2011; Madron, 2016c). Semi-quantification of the degree of mitral regurgitation is also possible with Colour flow Doppler,

which provides a quick assessment of the severity of mitral regurgitation (Chetboul & Tissier, 2012).

Finally, tissue Doppler imaging (TDI) records the velocity of myocardial motion and is applied to assess myocardial synchronicity and systolic and diastolic function (Boon, 2011). TDI is mostly used to detect diastolic dysfunction, therefore its relevance in MMVD cases is limited (Fuentes, 2015).

The ACVIM consensus guidelines recommends echocardiographic examination for all stage B and stage C patients. Echocardiography identifies the presence of MMVD and quantifies the degree of chamber remodelling and cardiac function. Furthermore, it identifies the presence of increased left atrial pressures and pulmonary hypertension, which can ultimately result in left-sided heart failure. Echocardiography also aids in the recognition of stage B2 dogs, in which the degree of cardiac remodelling is enough to start medical therapy. Patients with a LA:Ao ratio ≥ 1.6 in the right parasternal short axis view in early diastole and with a LVIDd ≥ 1.7 measured with M-mode echocardiography meet the stage B2 criteria (Keene et al., 2019).

4.3– RADIOGRAPHY

Thoracic radiographs are an essential tool for monitoring patients with MMVD (Borgarelli & Haggstrom, 2010). The ACVIM consensus statement recommends the use of thoracic radiography in all dogs with MMVD in order to assess the hemodynamic significance of the disease. In stage B patients, thoracic radiographs are also important to acquire a baseline radiograph of the asymptomatic patient, as this will allow close monitoring of disease progression. Care should be taken when assessing thoracic radiographs, so that other possible concomitant primary respiratory diseases can be excluded, which could contribute to the clinical signs, such as the cough (Keene et al., 2019).

Thoracic radiographs allow an assessment of the severity of mitral regurgitation by visualization of left atrial enlargement, general heart enlargement and signs of left-sided congestive heart failure (Lord & Suter, 1999). Left atrial enlargement is the earliest radiographic sign and is considered more reliable for indirect estimation of mitral regurgitation than general heart enlargement (Lord & Suter, 1999; Hansson, Haggstrom, Kvart, & Lord, 2009). Left atrial enlargement is usually associated with dorsal displacement of the trachea and left mainstem bronchus on the lateral view, a dorsocaudal bulging of soft tissue opacity on the lateral view and an area of increased opacity superimposed to the cardiac silhouette on the ventrodorsal view (Hansson et al., 2009). Dogs with MMVD normally do not develop signs of heart failure without some degree of left atrial enlargement, except on those rare cases when a rupture of a first-order chordae tendineae leads to acute heart failure. Therefore, assessment of left atrial size, either by radiography or echocardiography, is very important to identify patients at risk of developing heart failure (Malcom, Visser, Phillips, & Johnson, 2018).

A recent study described an alternative method to estimate left atrial size radiographically, known as vertebral left atrial size (VLAS). To determine the VLAS, a line is drawn on the lateral view, starting from the centre of the most ventral aspect of the carina and finishing in the most caudal aspect of the left atrium where it intersects with the dorsal border of the caudal vena cava. Afterwards, a second line with the same length as the first is drawn, beginning on the cranial edge of the 4th thoracic vertebra. A VLAS cut-off value of 2.3 has been suggested as an indicator of left atrial enlargement. Results suggest that this new method is a good predictor of left atrial enlargement in dogs with MMVD and that it has a good correlation with the echocardiographic measurements of the left atrium (Malcom et al., 2018).

General heart enlargement can be judged by a subjective increase of the cardiac silhouette's length and width, by a dorsal displacement of the trachea on the lateral view, by observation of a rounder cardiac silhouette and by the measurement of the Vertebral Heart Score (VHS) (Hansson et al., 2009). The VHS allows an objective evaluation of the dimensions of the cardiac silhouette, by measuring the cardiac long axis and short axis on the lateral view. These two axes are then summed up and compared with the length of the thoracic spine, starting on the cranial border of the 4th thoracic vertebra (Guglielmini et al., 2009). A VHS value of 10.5 has been suggested as the upper limit to a normal heart size, but since some dog breeds are known to have variations in thoracic conformation and cardiac dimensions, normal VHS values have been proposed for other breeds (Lamb, Wikeley, Boswood, & Pfeiffer, 2001; Buchanan, 2015). This is considered a good method to evaluate cardiomegaly associated with eccentric hypertrophy secondary to volume overload, which is the case of MMVD (Nakayama, Nakayama, & Hamlin, 2001; Guglielmini et al., 2009). Nevertheless, this technique should be used in combination with other radiographic signs (Guglielmini et al., 2009). The inclusion criteria to decide whether or not a stage B dog should start medical treatment with pimobendan has been established (Boswood et al., 2016). Because these criteria rely on echocardiography, and since this diagnostic method may not be available for all veterinary clinical practices, it has been proposed that patients with subclinical MMVD and a VHS > 11.7 would benefit from starting therapy with pimobendan (Vitt et al., 2017).

The determination of the presence of left-sided heart failure is based on the observation of radiographic signs of pulmonary oedema, which include the dilation of the pulmonary veins and an increased opacity of the pulmonary field. (Hansson et al., 2009). The elevation of left-sided filling pressures in the left atrium can cause pulmonary venous hypertension, which will, in turn, increase the width and opacity of the pulmonary veins. These veins become then more evident than the corresponding pulmonary arteries (Ware & Bonagura, 1999; Rosenkranz et al., 2016). Pulmonary venous hypertension is not necessarily a sign of heart failure, but it does precede the onset of heart failure, hence, it can be used to identify at-risk patients (Bahr, 2018). Radiographically, the increased lung opacity can be observed as an interstitial pattern, an alveolar pattern or a mixed interstitial-alveolar pattern (Diana et al., 2009; Hansson et al.,

2009). When heart failure develops secondary to a volume overload caused by mitral insufficiency, the pulmonary capillary pressure is increased. This will lead to a movement of fluid to the interstitial space and when this movement exceeds the capacity of the lymphatic drainage, there is an accumulation of interstitial fluid (Ware & Bonagura, 1999). Hence, an interstitial pattern is expected in the earlier phase of cardiogenic pulmonary oedema (Diana et al., 2009). As the capillary fluid continues to accumulate, the interstitial pressure rises and the fluid begins to build up in the alveoli, which is why the alveolar pattern appears in a later phase of heart failure (Ware & Bonagura, 1999; Diana et al., 2009).

In dogs, it is believed that cardiogenic pulmonary oedema develops initially in the perihilar region (Ware & Bonagura, 1999). However, a previous study with 61 dogs with pulmonary oedema secondary to mitral insufficiency reported that only 11.5 % of these dogs presented with a perihilar distribution of the oedema, while the remaining dogs had either a diffuse (18%) or a patchy (70.5%) distribution. These findings suggest that at the time the diagnosis is made, pulmonary oedema has spread to other areas of the lung field, making other distributions more prevalent (Diana et al., 2009). The same study stated that 65.6% of the dogs had a symmetric radiographic distribution of the pulmonary oedema, affecting mainly the caudal lung lobes. From the remaining 21 dogs with an asymmetric distribution, 18 had involvement of the right caudal lung lobe. The authors suggested that the asymmetry seen in these dogs could be related to a central or an eccentric mitral regurgitant jet. Nevertheless, more studies are necessary to confirm this hypothesis (Diana et al., 2009).

Pulmonary arterial hypertension is also a common complication in dogs with MMVD (Borgarelli et al., 2015). Initially, pulmonary arterial hypertension develops secondary to the increased left-sided filling pressures and pulmonary venous hypertension. As these pressures continue to increase, the pulmonary capillaries begin to remodel. This will increase the vascular resistance to the blood flow, further increasing the pulmonary arterial pressure. At this stage, the remodelling changes in the arterial bed can be permanent, and the pulmonary arterial pressure cannot be reversed (Guazzi & Arena, 2010). On radiography, this can be seen as an enlargement of both the pulmonary arteries and veins, although this is an uncommon finding (Bahr, 2018). Increased pulmonary arterial pressures can, in turn, induce right ventricular remodelling and culminate with right-sided heart failure (Guazzi & Arena, 2010). Usually, in these cases, we can identify radiographic signs of right heart enlargement, hepatosplenomegaly, and presence of pleural or abdominal fluid (Bahr, 2018).

4.4– ELECTROCARDIOGRAPHY

Electrocardiography is another important diagnostic tool that allows an assessment of heart rate and heart rhythm (Wess & Torti, 2018). Arrhythmias are a rather common finding in dogs with MMVD, although these are rarely symptomatic. In a previous study in which 36 dogs with MMVD underwent a Holter monitoring, 50% of the dogs with subclinical disease had

supraventricular arrhythmias, while 57% had ventricular arrhythmias and 21% had both ventricular and supraventricular arrhythmias. Among the population of dogs with clinical disease, 72% had supraventricular arrhythmias, 86% had ventricular arrhythmias and 68% had both ventricular and supraventricular arrhythmias. Hence, both the frequency and the severity of the arrhythmias seems to be higher in patients with clinical disease. (Crosara et al., 2010). In this context, atrial fibrillation is a common supraventricular arrhythmia seen in dogs with MMVD. The development of atrial fibrillation is associated with severe atrial dilation, which in MMVD is secondary to chronic volume overload (Crosara et al., 2010; Wess & Torti, 2018). This is especially important because atrial fibrillation has been associated with a higher rate of mortality in medium and large breed dogs with MMVD (Jung, Sun, Griffiths, & Kittleson, 2016). Electrocardiography can also help to determine whether a patient's clinical signs can be attributable to heart failure. Dogs with cough and dyspnoea that present with sinus arrhythmia and reasonably slow heart rates are less likely to be in heart failure. On the other hand, dogs with the same clinical signs and with sinus rhythm or sinus tachycardia are much more likely to be in heart failure (Keene et al., 2019).

4.5– FURTHER DIAGNOSTIC RECOMMENDATIONS

The ACVIM consensus guidelines provides further recommendations for the diagnosis and monitoring of dogs with MMVD. Stage A dogs, which are the breeds with a known predisposition to MMVD, namely CKCS, Dachshunds and miniature and toy Poodles, should be submitted to regular check-ups in order to assess if the disease has progressed. Furthermore, all stage B patients, which are the ones that are already affected with the disease but have not yet developed heart failure, should also have their blood pressure measured, in order to exclude concurrent systemic hypertension (Keene et al., 2019).

For stage C and D patients, which are the ones with present or past clinical signs of heart failure, refractory or not to treatment, basic laboratory tests and blood pressure measurements are also recommended, alongside with echocardiography, serum NT-proBNP measurement and thoracic radiography. These laboratory tests include a complete blood count, a serum biochemical profile and urinalysis. This is especially important if the clinician is planning to start treating the heart failure (Keene et al., 2019).

5. TREATMENT

Treatment of dogs with MMVD should be done according to the clinical stage of the disease. The ACVIM consensus statement provides treatment guidelines according to clinical staging (Keene et al., 2019).

Dogs that meet the stage B2 criteria should start treatment with pimobendan (Keene et al., 2019). Pimobendan inhibits phosphodiesterase III activity and increases calcium sensitivity,

which increase myocardial contractility and promote arteriolar vasodilation, reducing afterload and improving cardiac output (Atkins & Haggstrom, 2012). Pimobendan prolongs the onset of heart failure in dogs with MMVD by approximately 15 months and reduces the likelihood of development of heart failure by nearly one-third (Boswood et al., 2016).

The ACVIM panel also recommends starting dietary treatment in stage B2 patients. This diet should contain mild sodium restriction and should be highly palatable with adequate protein and caloric content in order to maintain a good body condition (Keene et al., 2019).

Half of the ACVIM panellists also advise starting medical treatment with angiotensin-converting enzyme inhibitors (ACEI) (Keene et al., 2019). ACEI such as enalapril, benazepril and captopril, block the angiotensin converting enzyme that is responsible for the conversion of angiotensin I to angiotensin II, suppressing the effects of the RAAS. It is believed that RAAS suppression will contribute to a more stable haemodynamic condition, by inhibiting the vasoconstriction of arterioles and veins, reducing fluid retention and preventing cardiac remodelling (Atkins & Haggstrom, 2012). A former study reported that chronic treatment of asymptomatic MMVD patients with enalapril delayed the onset of heart failure by approximately 4 months, which shows that this drug is not as effective as pimobendan in pre-clinical patients (Atkins et al., 2007).

For stage C patients in need of acute treatment in a hospital basis, intravascular (IV) furosemide should be started (Keene et al., 2019). Furosemide is a diuretic that acts on the ascending portion of the loop of Henle. By promoting diuresis, furosemide decreases intravascular volume, reduces left ventricular filling pressures and allows lymphatic drainage of tissue fluid, contributing to the resolution of pulmonary oedema (Strickland, 2015). In patients with life-threatening pulmonary oedema, administration of furosemide at a constant rate infusion (CRI) should be considered. Once the patient's pulmonary oedema and respiratory signs improve, IV furosemide should be discontinued and per os (PO) furosemide should be started. It is important that patients receiving diuretic therapy have free access to water (Keene et al., 2019).

Acute stage C patients may also need oxygen supplementation and thoracentesis or abdominal paracentesis in order to remove effusions that contribute to respiratory distress. Some dogs may also require the use of sedation. The ACVIM panellists frequently resort to opioids, such as butorphanol, or a combination of an opioid with an anxiolytic agent, like the combination of buprenorphine with acepromazine (Keene et al., 2019). Opioids do not affect myocardial contractility or vascular tone, which is why they are often used in cardiac patients (Strickland, 2015).

As previously mentioned, chronic stage C patients should be continued with PO furosemide. Patients should have their serum creatinine, blood urea nitrogen and electrolyte concentrations measured 3 to 14 days after starting their treatment since furosemide can lead to the development of azotaemia and hypokalaemia (Strickland, 2015; Keene et al., 2019). If medical

treatment with pimobendan or ACEI (such as enalapril or benazepril) have not yet been initiated, then it should be started at this point (Keene et al., 2019).

Spironolactone is also recommended for medical management of chronic stage C dogs (Keene et al., 2019). It has been shown that spironolactone combined with conventional therapy reduces the risk of mortality in dogs with MMVD. Spironolactone is an aldosterone receptor-antagonist that antagonizes the effects of aldosterone in heart failure, by decreasing water and sodium retention that contributes to pulmonary oedema and by counteracting cardiac remodelling (Bernay et al., 2010).

For patients that are presented with atrial fibrillation secondary to left atrial enlargement, treatment with diltiazem, often in combination with digoxin, is recommended (Crosara et al., 2010; Keene et al., 2019).

Dietary treatment in stage C and D patients is also very important, in order to prevent cardiac cachexia, which defines muscle loss secondary to chronic heart failure. Cardiac cachexia is associated with increased morbidity and mortality and reduced quality of life (Freeman, 2009; Keene et al., 2019). In order to prevent cardiac cachexia, an adequate calorie and protein intake should be maintained, and a moderate sodium restriction should be ensured. In dogs with decreased appetite and muscle loss supplementation with omega-3 fatty acids should also be considered (Keene et al., 2019).

Stage D patients have clinical signs of heart failure unresponsive to conventional treatment, hence, these dogs require increasing doses of furosemide or the equivalent dosage of torsemide (Keene et al., 2019). Torsemide is also a loop diuretic that has a longer duration of action and a greater potency than furosemide. Furthermore, torsemide improves diuresis in dogs that have developed diuretic resistance with long-term furosemide treatments (Peddle et al., 2012). Torsemide should then be reserved for patients that have developed an inadequate response to furosemide (Keene et al., 2019).

Arterial vasodilators, such as hydralazine or amlodipine, are also recommended in patients that can tolerate these (Keene et al., 2019). Arterial vasodilators increase cardiac output and decrease mitral regurgitation, by decreasing afterload and allowing a bigger blood volume to flow into the aorta (Strickland, 2015). The use of arterial vasodilators should be monitored with arterial blood pressure measurement. If the patient develops pulmonary hypertension, the use of sildenafil, a phosphodiesterase-5 inhibitor that promotes pulmonary arterial vasodilation, should also be considered (Brown, Davison, & Sleeper, 2010; Keene et al., 2019).

Despite medical advances in the management of heart failure patients, dogs with severe mitral regurgitation secondary to MMVD still have a poor prognosis (Serres et al., 2007). Surgical treatment for MMVD has successfully improved the survival of dogs with severe mitral regurgitation. Nonetheless, mitral valve repair or replacement has been done in only a few cases, mostly due to the difficulties in performing cardiopulmonary bypass in veterinary patients (Uechi, 2012).

6. PROGNOSIS

Although mitral valve disease is an important cause of left-sided heart failure in dogs, it is usually a well-compensated disease with a long preclinical period (Serfass et al., 2006; Borgarelli & Haggstrom, 2010). In one recent study, that included asymptomatic dogs diagnosed with MMVD, 82% of the dogs remained asymptomatic 12 months after their inclusion in the study (Chetboul et al., 2009). Another study that evaluated the efficacy of pimobendan, a selective inhibitor of phosphodiesterase 3, in delaying the onset heart failure in dogs with cardiac enlargement secondary to mitral valve disease, showed a median time before the onset of heart failure of 1228 days for the pimobendan group and 766 days for the placebo group (Boswood et al., 2016). Both these studies provide some evidence that preclinical MMVD is a relatively benign condition in dogs. Nevertheless, it is important to retain that MMVD remains an important cause of heart failure and cardiac-related death (Borgarelli et al., 2012).

III INTRODUCTION AND OBJECTIVES

MMVD is considered the most common cardiovascular disease reported in dogs and a high prevalence has been reported in dogs attending primary-care practices in England (Sisson et al., 1999; Mattin et al., 2015). MMVD can result in mitral regurgitation, causing an increased volume load which often culminates with left-sided heart failure (Strickland, 2015). However, most patients undergo a long preclinical period before experiencing any clinical signs (Boswood et al., 2016).

Although many risk factors have been identified (Mattin et al., 2015), little has yet been published regarding the possible effects that neutering status could have on the development of MMVD. Hence, the purpose of this retrospective study was to assess whether neutering status affects cardiac remodelling in both female and male patients from a study population of 582 dogs diagnosed with MMVD.

IV MATERIALS AND METHODS

1. INCLUSION CRITERIA

For this retrospective study, the database of the Small Animal Teaching Hospital, University of Liverpool, United Kingdom, was searched for all the dogs diagnosed with MMVD between January 2008 and December 2016.

Dogs were excluded if BW (body weight) > 20 kg or if they also suffered from significant congenital heart disease, such as mitral valve dysplasia, or an acquired cardiovascular disorder that could affect our measurements, such as dilated cardiomyopathy. Dogs with clinical findings that could affect cardiac remodelling, such as systemic hypertension, anaemia or hypovolaemia, were also excluded. Finally, dogs were excluded if, at the time of the heart scan they presented with pyrexia of unknown origin, which could be caused by bacterial endocarditis.

Dogs with mild congenital heart disease were included if this was considered to be haemodynamically insignificant, for example, mild aortic stenosis, mild pulmonic stenosis, minor atrial septal defect or a restrictive ventricular septal defect.

The study protocol was reviewed and approved by the Veterinary Research Ethics Committee of the University of Liverpool (ethical approval number: VREC483).

2. CLINICAL DATA

The hospital's patient record and management software (Tristan) was consulted and all dogs with a diagnosis of MMVD were recruited. Afterwards, the same software was used to review the medical records and to determine the date of birth, sex, neutering status and breed of the previously identified patients. An assessment of the dog's clinical history was also made in order to identify any concomitant systemic diseases that could potentially influence the results. The hospital's echocardiographic database (EchoPAC) was consulted, and the echocardiographic measurements of the previously identified patients were recorded.

To help assess the association between neutering status and cardiac remodelling, dogs were categorized in four groups: FE (female entire), FN (female neutered), ME (male entire) and MN (male neutered).

3. ECHOCARDIOGRAPHIC DATA

Transthoracic two-dimensional (2D) echocardiographic studies were performed by board-certified (ECVIM or ACVIM) cardiologists or cardiology residents under their supervision. A single-lead electrocardiogram was acquired simultaneously. The standard echocardiographic views were obtained with the dogs in right and left lateral recumbency; the images were

recorded and then assessed for offline measurements. None of the dogs were sedated during the echocardiographic examination.

For each dog the LA:Ao ratio was assessed from the right parasternal short-axis view with the 2D method (Figure 5). This ratio was measured after the QRS complex, at the first frame in which the aortic valve closes, which indicates the beginning of diastole. The measurements were considered within normal limits if LA:Ao < 1.5 (Hansson et al., 2002).

Figure 5. Representation of a right parasternal short-axis view used for measuring the LA:Ao ratio. Courtesy of Elizabeth Bode, University of Liverpool.



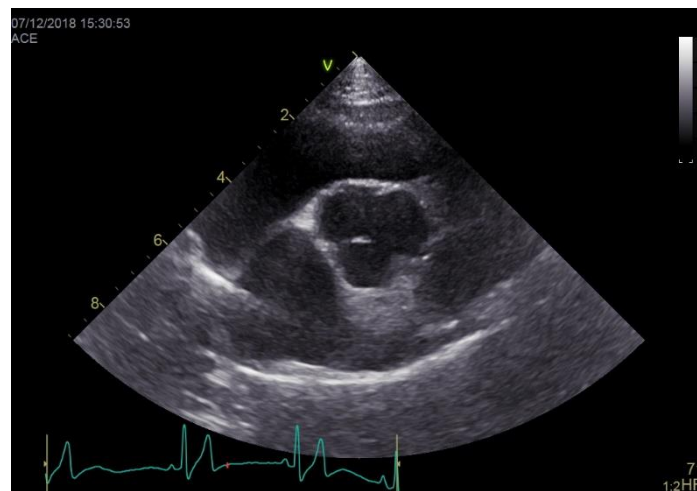

The LAm_{ax}:Ao ratio was obtained from the 2D Mode by dividing the left atrium maximal dimension measured in the right parasternal long axis four-chamber view (Figure 6) with the maximal distance between the aortic leaflets obtained in the right parasternal long-axis left ventricular outflow view (Figure 1B), as previously reported. The maximum dimension of the left atrium (LA) was obtained during systole, at the last frame before the mitral valve opened, by splitting the LA into two halves parallel to the mitral valve annulus. LAm_{ax}:Ao > 2.4 was considered a sign of cardiac remodelling (Strohm, Visser, Chapel, Drost, & Bonagura, 2018).

Figure 6. Representation of a right parasternal long-axis four chamber view used for measuring the LAmx:Ao ratio. Courtesy of Elizabeth Bode, University of Liverpool.



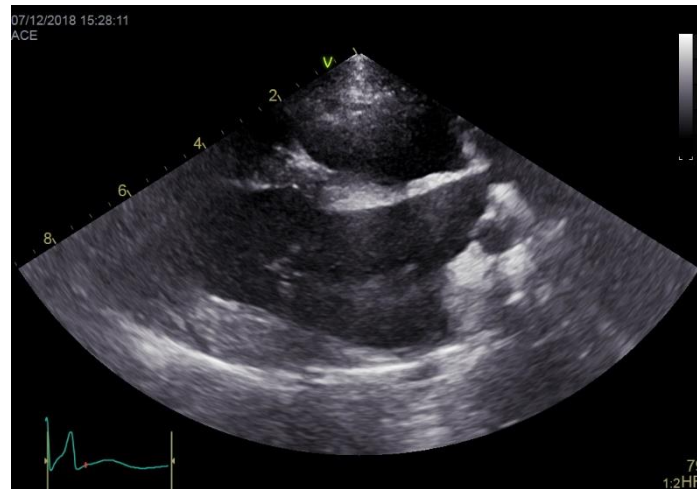

The left ventricular internal diameter at end diastole (LVIDd) and the left ventricular internal diameter at end systole (LVIDs) were measured using M-mode and obtained from the right parasternal short axis view at the level of the chordae tendineae (Figure 7). These measurements were indexed for body weight as previously described. A LVIDd > 1.85 and a LVIDs > 1.26 were considered abnormal (Cornell et al., 2004).

Figure 7. Representation of a M-mode image obtained from the right parasternal short axis view at the level of the chordae tendineae used for measuring the LVIDd and the LVIDs. Courtesy of Elizabeth Bode, University of Liverpool.



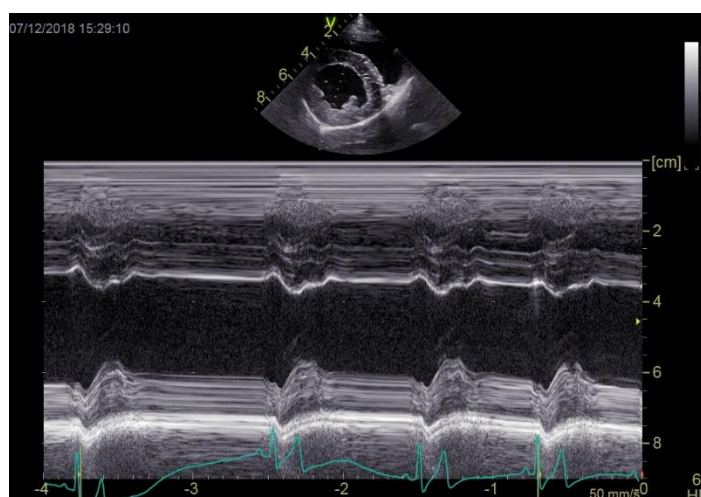

The number of echocardiographic exams for each case was noted, but only the measurements of the last examination were included in the present study.

4. STATISTICAL ANALYSIS

Data was collected and inserted into Excel (Microsoft, USA). Statistical analysis was performed using SPSS version 24.0 (IBM, USA). The normality of the data was assessed by visual inspection of histograms and with the Kolmogorov-Smirnov normality test.

Descriptive statistics were applied. Results were reported as mean (\pm standard deviation) when they were normally distributed and as median (interquartile range) when they were non-normally distributed.

Age and BW were compared between the four groups using one-way ANOVA and Tukey HSD test.

The odds ratio was calculated to evaluate the association between the male gender and the presence of cardiac remodelling and to evaluate the association between the breed Cavalier King Charles spaniel and the presence of cardiac remodelling.

LVIDs and LVIDd were compared between FE vs FN and ME vs MN using the independent t-test for normally distributed variables, while LA:Ao and LAmx:Ao were compared using the Mann-Whitney U Test for non-normally distributed variables.

Statistical significance was accepted if $p < 0.05$.

V RESULTS

1. STUDY POPULATION

Five hundred and eighty-two ($n = 582$) dogs met the inclusion criteria. Two hundred and fifty-nine were female (44.5%) [24 FE (4.1%) and 235 FN (40.4%)]. Three hundred and twenty-three were male (55.5%) [115 were ME (19.8%) and 208 MN (35.7%)].

Cavalier King Charles spaniels were the most common breed ($n = 176$, 30.4%), followed by cross breeds ($n = 85$, 14.68%), English cocker spaniels ($n = 57$, 9.8%) and Jack Russel terriers ($n = 25$, 4.32%). Other breeds represented included Shih Tzu dogs ($n = 21$), miniature Schnauzer ($n = 20$), Yorkshire terrier ($n = 19$), West Highland white terrier ($n = 16$), chihuahua ($n = 14$), bichon frisé ($n = 14$), English springer spaniel ($n = 8$), and Staffordshire bull terriers ($n = 7$), among others (table 1).

There were significant differences in age between FE vs FN ($p = 0.010$) and FE vs MN ($p = 0.035$). Mean age was 8.26 ± 2.96 years for the FE group, 9.41 ± 2.88 years for the FN group. Mean age for the ME group was 8.76 ± 3.83 years and 9.22 ± 2.94 years for the MN group. There were no significant differences between FE vs ME ($p = 0.101$), FN vs ME ($p = 0.527$), FN vs MN ($p = 0.810$) and ME vs MN ($p = 0.932$).

BW distribution between ME and MN was significantly different ($p = 0.011$). The mean BW was 9.93 ± 3.58 kg for the ME group and 11.97 ± 3.68 kg for the MN group. There were no significant differences in BW between FE vs FN ($p = 0.960$), FE vs ME ($p = 0.996$), FE vs MN ($p = 0.474$), FN vs ME ($p = 0.514$) and FN vs MN ($p = 0.140$). Mean BW for the FE group was 11.6 ± 2.69 kg and for the FN group was 11.9 ± 4.25 kg.

2. ECHOCARDIOGRAPHIC FINDINGS

The LVIDd distribution between ME and MN was significantly different ($p = 0.045$). The mean LVIDd was 1.73 ± 0.40 for ME dogs and 1.64 ± 0.38 for MN dogs. There wasn't a significant difference between the FE group and FN group ($p = 0.220$). The mean LVIDd for FE dogs was 1.57 ± 0.29 and the mean for the FN group was 1.66 ± 0.35 .

Graphic 1. Box-and-whiskers plots of LVIDd between Male Entire (ME) vs Male Neutered (MN) and Female Entire (FE) vs Female Neutered (FN).



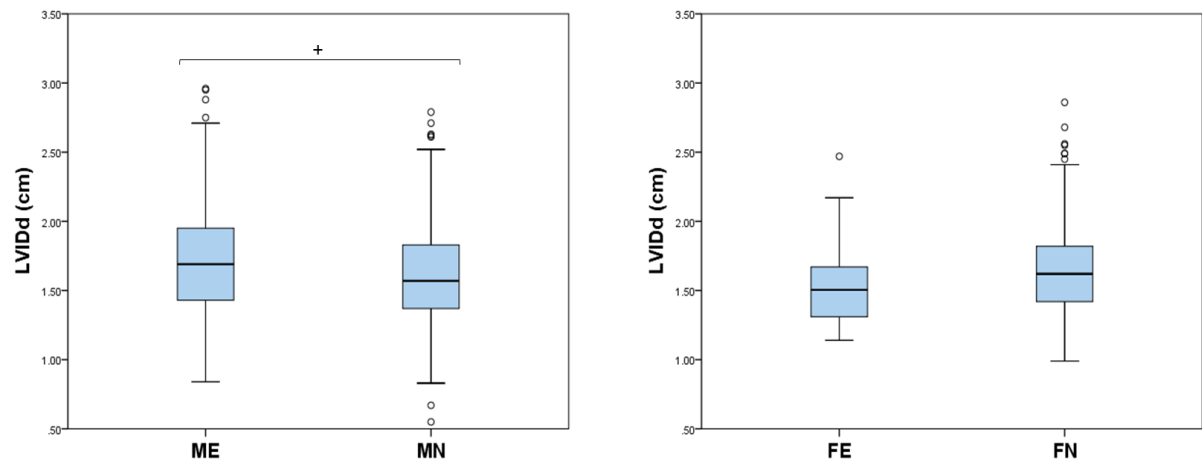

+ if $P < 0.05$; ++ if $P < 0.01$.

Regarding the LVIDs, between the FE and FN ($p = 0.700$) and the ME and MN ($p = 0.070$), there were no significant differences between the groups. The mean LVIDs was 0.95 ± 0.18 for the FE group, 0.96 ± 0.21 for the FN group, 0.97 ± 0.23 for the ME group, and 1.02 ± 0.28 for the MN group.

Graphic 2. Box-and-whiskers plots of LVIDs between Male Entire (ME) vs Male Neutered (MN) and Female Entire (FE) vs Female Neutered (FN).



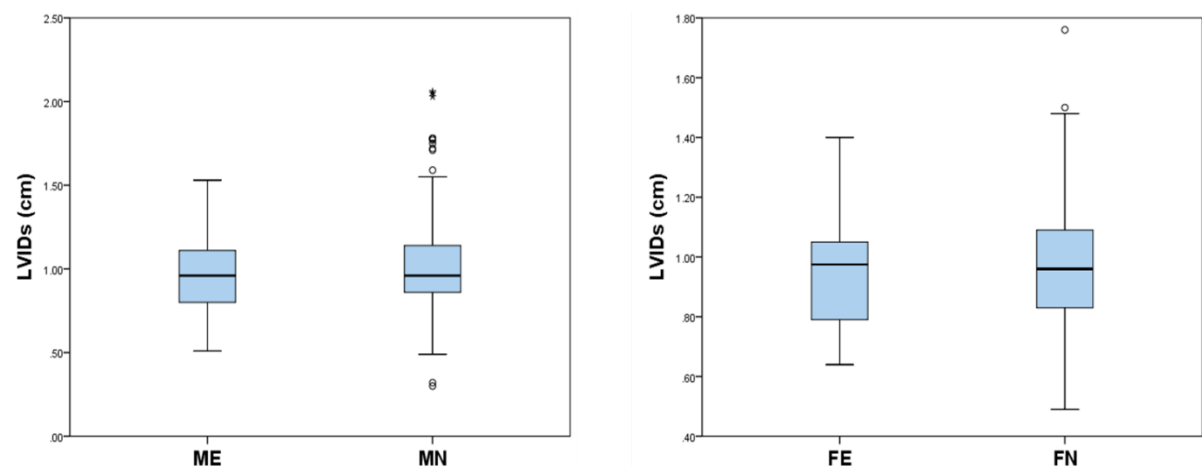

The LA:Ao distribution between ME and MN was significantly different ($p = 0.031$). The median LA:Ao was 1.45 (1.29 – 1.77) for ME dogs, while for MN dogs the median was 1.43 (1.24 – 1.76). There were no statistically significant differences between the FE and the FN group ($p = 0.344$). The median for the FE group was 1.38 (1.26 – 1.58) and for the FN group was 1.45 (1.29 – 1.77).

Graphic 3. Box-and-whiskers plots of LA:Ao between Male Entire (ME) vs Male Neutered (MN) and Female Entire (FE) vs Female Neutered (FN).



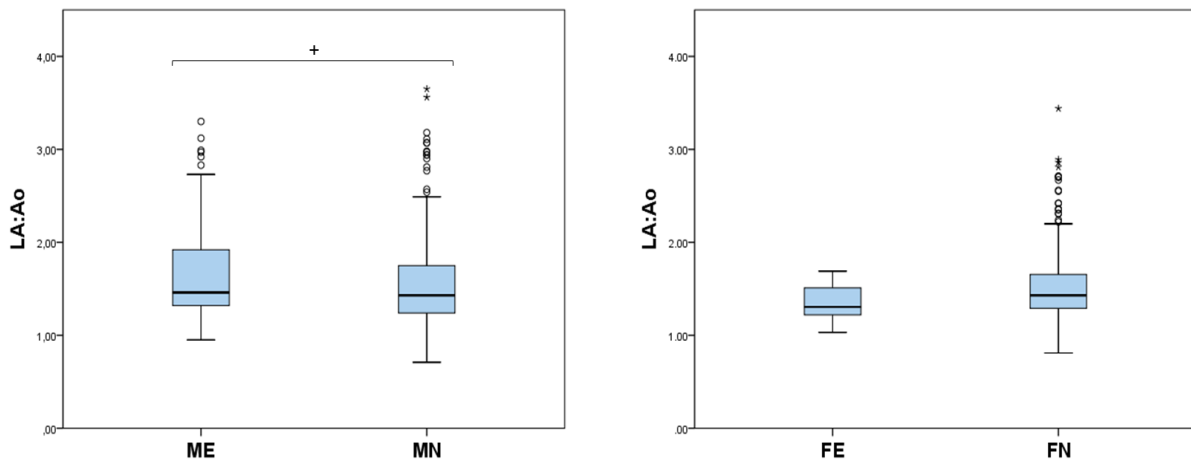

+ if $P < 0.05$; ++ if $P < 0.01$.

LMax:Ao distribution was significantly different between ME and MN dogs ($p = 0.002$). The median LMax:Ao was 2.50 (2.15 – 2.98) for the ME group and 2.44 (2.08 – 3.03) for the MN group. There were no statistically significant differences between the FE and the FN group ($p = 0.208$). The median for the FE dogs was 2.30 (2.05 – 2.69) and for the FN dogs was 2.50 (2.15 – 2.98).

Graphic 4. Box-and-whiskers plots of LMax:Ao between Male Entire (ME) vs Male Neutered (MN) and Female Entire (FE) vs Female Neutered (FN).



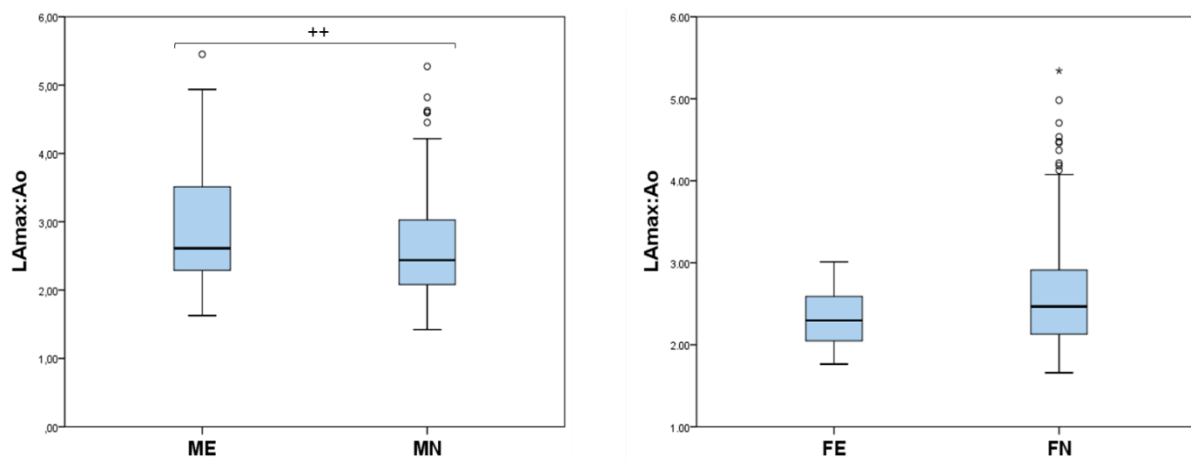

+ if $P < 0.05$; ++ if $P < 0.01$.

The male gender was not significantly associated with the presence of cardiac remodelling (Odds Ratio 0.97; 95% confidence interval, 0.692 to 1.360). Furthermore, the breed CKCS was not significantly associated with the presence of cardiac remodelling (Odds Ratio 1.4; 95% confidence interval, 0.979 to 2.068).

VI DISCUSSION

This study shows that neutering status may influence the development of MMVD in male dogs. Between ME and MN dogs, statistically significant differences were found in LVIDd, LA:Ao and LAmx:Ao, even though LVIDs was not significantly different. Given that mean LVIDd and median LA:Ao and LAmx:Ao were higher in ME dogs than in MN dogs, this indicates that entire male dogs may have a higher risk of developing cardiac remodelling secondary to MMVD than castrated dogs. Nonetheless, the echocardiographic changes found between male entire and male neutered dogs were rather small, hence it is hard to know whether these changes are clinically relevant. On the other hand, between the FE and FN groups no statistically significant differences were found. However, since the FE population was rather small ($n = 24$), this sample may not be truly representative of the FE population. Thus, it is hard to know whether in fact neutering status affects cardiac remodelling secondary to MMVD in the female population.

Increased LVIDd is associated with worsening left ventricular volume overload, which in MMVD is due to haemodynamically significant mitral regurgitation (Boon, 2011). Therefore, LVIDd can be used as an indicator of disease severity in MMVD. In a previous study, increased LVIDd values were associated with a higher risk of death in patients with MMVD, demonstrating that LVIDd could also be used as a predictor of mortality. It was hypothesized that increasing ventricular diameters would increase afterload, which would, in turn, increase myocardial work and promote decompensation (Moonarmart et al., 2010).

LVIDs reflects left ventricular systolic function (Boon, 2011). Patients with MMVD and moderate heart failure seem to have some degree of systolic dysfunction (Borgarelli et al., 2007). Reduced myocardial function in MMVD can occur due to lack of adequate eccentric hypertrophy when the volume overload stimulates chamber dilation to compensate for the mitral regurgitation. Nevertheless, myocardial dysfunction is considered an uncommon finding in small breed dogs with MMVD (Borgarelli et al., 2007). LVIDs is not affected by cardiac remodelling, since in dilated hearts the myocardium should still be able to shorten to normal systolic dimensions. It is only when the intrinsic contractility of the myocardium starts to decrease that the left ventricular systolic dimensions will increase (Boon, 2011). Considering that high values of LVIDs are not always present in dogs with moderate MMVD and that this is not a parameter of cardiac remodelling, this could explain why no significant differences were found between ME and MN dogs.

Left atrial enlargement is related to the severity of mitral regurgitation. Because the left atrium has a three-dimensional asymmetrical enlargement, on 2D echocardiography this enlargement may not be apparent. Therefore, more than one plane should be used to assess if left atrial enlargement is present (King, Gopal, Keller, Sapin, & Schroder, 1994; Boon, 2011). Left atrial enlargement secondary to mitral regurgitation is usually seen before there's any ventricular

remodelling (Boon, 2011). The likelihood of developing heart failure increases with increasing left atrial dimensions because left atrial enlargement reflects increasing left atrial pressures (Rishniw & Erb, 2000). The LA:Ao and LAmx:Ao can be used to assess left atrial enlargement. LA:Ao is considered an important prognostic variable and increasing values of LA:Ao has been associated with decreased survival (Sargent et al., 2015). The fact that both echocardiographic measurements of left atrial enlargement had statistically significant differences between ME and MN dogs strongly supports the hypothesis that entire males are more severely affected than male neutered dogs.

Many aspects of the pathophysiology of MMVD remain unclear. Bearing in mind the results of this study, it is possible that androgenic hormones could play a role in the pathogenesis of this disease. In fact, a previous study reported that testosterone can increase platelet thromboxane A₂ receptor density in human patients and promote platelet aggregation (Ajayi, Mathur, & Halushka, 1995). In rats, it has also been shown that testosterone has the same effect in thromboxane A₂ receptor density (Matsuda, Ruff, Morinelli, Mathur, & Halushka, 2017). Furthermore, in human patients, exogenous testosterone therapy has been associated with thrombotic events (Ruijter, Ouwens, & Kaufman, 2013). It can then be hypothesized that by increasing thromboxane A₂ receptor density in the platelets, testosterone may potentiate platelet aggregation in the damaged endothelium at the level of the mitral valve, and these platelets would, in turn, release a serotonin signal, leading to the activation of the quiescent VICs and promoting the extracellular matrix changes that characterize MMVD. Consequently, male entire dogs would develop more severe mitral regurgitation, leading to increasing left atrial size and left ventricular internal diameters at end diastole. This theory could then explain why male entire dogs with MMVD would be more affected and present more cardiac remodelling than neutered dogs. However, it is important to attain in both these studies platelet aggregation responses occurred secondary to supraphysiological testosterone concentrations (Ajayi, Mathur, & Halushka, 1995; Matsuda et al., 2017); hence, caution is needed when extrapolating these results. Nevertheless, it could be worth investigating whether testosterone does, in fact, play a role in the pathogenesis of MMVD.

Male dogs did not present higher odds of developing cardiac remodelling. However, since both neutered and entire dogs were considered in this statistical analysis, this finding does not necessarily contradict the hypothesis that testosterone may be involved in the pathophysiology of MMVD.

To the author's knowledge, this is the first study to describe a possible relation between neutering status and cardiac changes secondary to MMVD. A former retrospective study that examined the prevalence of MMVD and heart failure in 942 small size dog breeds reported that the prevalence of MMVD was not significantly changed with neutering status in both female and male dogs (Serfass et al., 2006). However, from the 503 male dogs that were included in the previous study, only 74 were neutered, while the present study included a much

higher number of neutered males ($n = 208$). Furthermore, in the former study, from the 136 dogs that had a left-apical systolic murmur, only 63 were subjected to an echocardiographic exam and disease severity was not assessed according to the neutering status.

Dogs with moderate to severe cardiovascular diseases or systemic diseases that could potentially affect the echocardiographic measurements were excluded from this study. The restriction of enrolment to dogs with body weight inferior to 20 kg allowed the exclusion of dogs that could have concurrent dilated cardiomyopathy. Canine dilated cardiomyopathy is characterized by cardiac enlargement, normally affecting large and medium-size breed dogs. This disease is associated with impaired systolic function, which echocardiographically would result in increased LVIDs values, which could affect this study's results (Stern & Meurs, 2017). Cavalier King Charles spaniels were over-represented in this study, accounting for approximately one-third of the study population. This data is also in agreement with previous studies, in which Cavalier King Charles spaniels were the most prevalent breed among dogs with MMVD (Mattin et al., 2015; Mattin, Boswood, Church, & Brodbelt, 2019). Other studies also identified Jack Russel terriers, Shih Tzu dogs, Miniature Schnauzer, Yorkshire terriers, and chihuahuas as being more predisposed to MMVD (Serfass et al., 2006; Mattin et al., 2019, 2015). Nevertheless, Cavalier King Charles spaniels did not present higher odds of having cardiac remodelling, which implies that although Cavalier King Charles spaniels are more predisposed to MMVD, the course of their disease progression is not much different from that of other dog breeds. This finding is consistent with previous studies (Borgarelli & Haggstrom, 2010; Keene et al., 2019).

Statistically significant differences in age were found between FE and FN dogs and between FE and MN dogs. The mean age for the FE group was 8.26 ± 2.96 years, somewhat lower than the mean ages for FN (9.41 ± 2.88 years) and MN groups (9.22 ± 2.94 years). Since MMVD can affect certain breeds at young ages and since female entire dogs have a higher incidence of mammary neoplasia and pyometra is also a rather common disease affecting unsprayed female dogs (Howe, 2015) – conditions that can be prevented by an ovariohysterectomy (Howe, 2015) – it is possible that MMVD was diagnosed before some of these dogs were submitted to a spaying procedure, which would explain why the mean age for female entire dogs was lower than the mean age for female neutered dogs. A former epidemiological study reported a mean age of 4.5 ± 3.2 years for Cavalier King Charles spaniels at the time of diagnosis of MMVD, which is consistent with this theory (Chetboul et al., 2004).

Regarding body weight, significant differences were only found between ME and MN dogs ($p = 0.011$). Mean BW was higher in MN (11.97 ± 3.68 kg) than in ME dogs (9.93 ± 3.58 kg). This finding is probably related to the fact that neutered dogs tend to gain more weight after castration (Howe, 2015).

This retrospective study has several limitations. Firstly, the study population in the FE group was small compared to the other groups and it is possible that this sample was not representative of the FE population. Nonetheless, a small population of FE dogs is something that would be expected since spaying is known to help to prevent female dogs to certain conditions, as previously mentioned (Howe, 2015). Secondly, some of the dogs included in this study were receiving cardiac medical treatment when they were included. Some cardiac drugs such as ACEI, spironolactone, and pimobendan can reduce cardiac remodelling, which could have affected these cases' echocardiographic measurements (Bernay et al., 2010; Atkins & Haggstrom, 2012; Boswood et al., 2018). Thirdly, fifty-seven English Cocker spaniels were included in this study. English Cocker spaniels are known to be predisposed to dilated cardiomyopathy, so patients with mild systolic dysfunction secondary to dilated cardiomyopathy could have been included (Stern & Meurs, 2017). Nevertheless, since all dogs were submitted to a complete echocardiographic examination, it is not likely that these dogs could have affected our results. Fourthly, our study population was quite heterogeneous, since it included dogs that ranged from stage B to stage D according to the staging system proposed by the ACVIM consensus panel (Keene, 2019). Fifthly, LA:Ao and LAmx:Ao were used to assess left atrial enlargement. Both these ratios are measured in one-dimensional planes and since the left atrium enlarges asymmetrically, these are not as accurate as left atrial volumetric measurements and three-dimensional echocardiographic measurements and may not reflect the atrial absolute size (King et al., 1994; Tidholm, Bodegard-Westling, Hoglund, Ljungvall, & Haggstrom, 2011).

VII CONCLUSION

Overall this study contributes for a better knowledge of the pathophysiology beneath MMVD in dogs, as it demonstrates that neutering status may indeed influence cardiac remodelling in MMVD patients and that male entire dogs may be more prone to developing cardiac changes secondary to MMVD.

From another side knowing that:

- Exogenous testosterone therapy has been associated with thrombotic events in human patients (Ruige et al., 2013);

and that:

- Testosterone increases platelet receptor density for thromboxane A2 in both humans and rats, which promotes platelet aggregation (Ajayi et al., 1995; Glueck et al., 2011);

it was hypothesized that testosterone in dogs could stimulate platelet aggregation in the damaged endothelium of the mitral valve, potentiating the serotonin signal that activates valvular interstitial cells, contributing to the pathogenesis of MMVD.

Hence, it would be interesting to assess testosterone concentrations in a population of male dogs with MMVD and compare these changes with their echocardiographic data to investigate this hypothesis.

However, such an assessment is beyond the scope of the present work, but it could be, nonetheless, an interesting subject for future investigations.

REFERENCES

- Ajayi, A. A. L., Mathur, R., & Halushka, P. V. (1995). Testosterone Increases Human Platelet Thromboxane A₂ Receptor Density and Aggregation Responses. *American Heart Association Journal*, 91, 2742–2747.
- Armstrong, P. W., Terrance, M. D., Stopps, T. P., Ford, S. E., & De Bold, A. J. (1986). Rapid ventricular pacing in the dog: pathophysiologic studies of heart failure. *Circulation*, 74, 1075–1084.
- Asano, K., Masuda, K., Okumura, M., Kadosawa, T., & Fujinaga, T. (1999). Plasma atrial and brain natriuretic peptide levels in dogs with congestive heart failure. *The Journal of Veterinary Medical Science*, 61, 523–529.
- Atkins, C. E., & Haggstrom, J. (2012). Pharmacologic management of myxomatous mitral valve disease in dogs. *Journal of Veterinary Cardiology*, 14, 165–184.
- Atkins, C. E., Keene, B. W., Brown, W. A., Coats, J. R., Crawford, M. A., DeFrancesco, T. C., Edwards, N. J., Fox, P. R., Lehmkuhl, L. B., Luethy, M. W., Meurs, K. M., Petrie, J.-P., Pipers, F. S., Rosenthal, S. L., Sidley, J. A., & Straus, J. H. (2007). Results of the veterinary enalapril trial to prove reduction in onset of heart failure in dogs chronically treated with enalapril alone for compensated, naturally occurring mitral valve insufficiency. *Journal of the American Veterinary Medical Association*, 231, 1061–1069.
- Atkinson, A. J., Colburn, W. A., DeGruttola, V. G., DeMets, D. L., Downing, G. J., Hoth, D. F., Oates, J. A., Peck, C. C., Schooley, R. T., Spiker, B. A., Woodcock, A., & Zeger, S. L. (2001). Biomarkers and surrogate endpoints: preferred definitions and conceptual framework. *Clinical Pharmacology and Therapeutics*, 69, 89–95.
- Aupperle, H., & Disatian, S. (2012). Pathology, protein expression and signaling in myxomatous mitral valve degeneration: comparison of dogs and humans. *Journal of Veterinary Cardiology*, 14, 59–71.
- Bahr, R. (2018). Canine and feline cardiovascular system. In Thrall, D. E. (Ed.) *Textbook of veterinary diagnostic radiology*. (7th ed.). (pp. 684–709). St. Louis, Missouri: Elsevier.
- Baisan, R. A., De Rosa, A., Di Loria, A., Vulpe, V., & Piantedosi, D. (2016). Cardiac biomarkers in clinical practice of dog and cat - a review. *Human and Veterinary Medicine*, 8, 50–58.
- Bernay, F., Bland, J. M., Haggstrom, J., Baduel, L., Combes, B., Lopez, A., & Kaltsatos, V. (2010). Efficacy of spironolactone on survival in dogs with naturally occurring mitral regurgitation caused by mixomatous mitral valve disease. *Journal of Veterinary Internal Medicine*, 24, 331–341.
- Biondo, A. W., Ehrhart, E. J., Sisson, D. D., Bulmer, B. J., Morais, H. S. A., & Solter, P. F. (2003). Immunohistochemistry of atrial and brain natriuretic peptides in control cats and cats with hypertrophic cardiomyopathy. *Veterinary Pathology*, 40, 501–506.
- Boon, J. A. (Ed.) (2011). *Veterinary echocardiography*. (2nd ed.). West Sussex: Wiley-Blackwell
- Borgarelli, M., Abbott, J., Braz-Ruivo, L., Chiavegato, D., Crosara, S., Lamb, K., Ljungvall, I., Poggi, M., Santilli, R. A., & Haggstrom, J. (2015). Prevalence and prognostic importance of pulmonary hypertension in dogs with myxomatous mitral valve disease. *Journal of Veterinary Internal Medicine*, 29, 569–574.

- Borgarelli, M., & Haggstrom, J. (2010). Canine degenerative myxomatous mitral valve disease: natural history, clinical presentation and therapy. *Veterinary Clinics of North America - Small Animal Practice*, 40, 651–663.
- Borgarelli, M., Tarducci, A., Zanatta, R., & Haggstrom, J. (2007). Decreased systolic function and inadequate hypertrophy in large and small breed dogs with chronic mitral valve insufficiency. *Journal of Veterinary Internal Medicine*, 21, 61–67.
- Borgarelli, M., Crosara, S., Lamb, K., Savarino, P., Rosa, G. La, Tarducci, A., & Haggstrom, J. (2012). Survival characteristics and prognostic variables of dogs with preclinical chronic degenerative mitral valve disease attributable to myxomatous degeneration. *Journal of Veterinary Internal Medicine*. 26, 69–75.
- Borgarelli, M., Zini, E., D'Agnolo, G., Tarducci, A., Santilli, R. A., Chiavegato, D., Tursi, M., Prunotto, M., & Haggstrom, J. (2004). Comparison of primary mitral valve disease in german shepherd dogs and in small breeds. *Journal of Veterinary Cardiology*, 6, 27–34.
- Boswood, A., Gordon, S. G., Haggstrom, J., Wess, G., Stepien, R. L., Oyama, M. A., Keene, B. W., Bonagura, J., MacDonald, K. A., Patteson, M., Smith, S., Fox, P. R., Sanderson, K., Wooley, R., Szatmari, V., Menaut, P., Church W. M., O'Sullivan, M. L., Jaudon, J.-P., Kresken, J.-G., Rush, J., Barret, K. A., Rosenthal, S. L., Saunders, A. B., Ljungvall, I., Deinert, M., Bomassi, E., Estrada, A. H., Palacio, M. J., Moise, N. S., Abbott, J. A., Fujii, Y., Spier, A., Luethy, M. W., Santilli, R. A., Uechi, M., Tidholm, A., Watson, P. (2018). Longitudinal analysis of quality of life, clinical, radiographic, echocardiographic, and laboratory variables in dogs with preclinical myxomatous mitral valve disease receiving pimobendan or placebo: the epic study. *Journal of Veterinary Internal Medicine*, 32, 72–85.
- Boswood, A., Haggstrom, J., Gordon, S. G., Wess, G., Stepien, R. L., Oyama, M. A., Keene, B. W., Bonagura, J., MacDonald, K. A., Patteson, M., Smith, S., Fox, P. R., Sanderson, K., Woolley, R., Szatmari, V., Menaut, P., Church, W. M., O'Sullivan, M. L., Jaudon, J.-P., Kresken, J.-G., Rush, J., Barret, K. A., Rosenthal, S. L., Saunders, A. B., Ljungvall, I., Deinert, M., Bomassi, E., Estrada, A. H., Palacio, M. J., Moise, N. S., Abbott, J. A., Fujii, Y., Spier, A., Luethy, M. W., Santilli, R. A., Uechi, M., Tidholm, A., & Watson, P. (2016). Effect of pimobendan in dogs with preclinical myxomatous mitral valve disease and cardiomegaly: the epic study - a randomized clinical trial. *Journal of Veterinary Internal Medicine*, 30, 1765–1779.
- Brown, A. J., Davison, E., & Sleeper, M. M. (2010). Clinical efficacy of sildenafil in treatment of pulmonary arterial hypertension in dogs. *Journal of Veterinary Internal Medicine*, 24, 850–854.
- Buchanan, J. W. (2015). Vertebral scale system to measure heart size in radiographs. *Veterinary Clinics of North America: Small Animal Practice*, 30, 379–393.
- Buchanan, J. W. (1972). Spontaneous left atrial rupture in dogs. In C. M. Bloor (Ed.), *Comparative pathophysiology of circulatory disturbances* (pp. 315–316). La Jolla, USA: University of California at San Diego.
- Cant, J. R., Haber, E., Barger, A. C., Smith, F. W., Burton, J. A., & Watkins, L. (2008). The renin-angiotensin-aldosterone system in congestive failure in conscious dogs. *Journal of Clinical Investigation*, 57, 1606-1617.
- Chetboul, V., Serres, F., Tissier, R., Lefebvre, H. P., Sampedrano, C. C., Gouni, V., Poujol, L., Hawa, G., & Pouchelon, J.-L. (2009). Association of plasma N-terminal pro-B-type natriuretic peptide concentration with mitral regurgitation severity and outcome in dogs

with asymptomatic degenerative mitral valve disease. *Journal of Veterinary Internal Medicine*, 23, 984–994.

Chetboul, V., & Tissier, R. (2012). Echocardiographic assessment of canine degenerative mitral valve disease. *Journal of Veterinary Cardiology*, 14, 127–148.

Chetboul, V., Tissier, R., Villaret, F., Nicolle, A., Déan, E., Benalloul, T., & Pouchelon, J.-L. (2004). Caractéristiques épidémiologiques, cliniques, écho-doppler de l'endocardiose mitrale chez le cavalier king charles en france : étude rétrospective de 451 cas (1995 à 2003). *Canadian Veterinary Journal*, 45, 1012–1015.

Corcoran, B., Black, A., Anderson, H., Dukes-McEwan, J., French, A., Smith, P., & Devine, C. (2004). Identification of surface morphologic changes in the mitral valve leaflets and chordae tendineae of dogs with myxomatous degeneration. *American journal of veterinary research*, 65, 198-206.

Cornell, C. C., Kittleson, M. D., Torre, P. D., Haggstrom, J., Lombard, C. W., Pedersen, H. D., Vollmar, A., & Wey, A. (2004). Allometric scaling of M-mode cardiac measurements in normal dogs. *Journal of Veterinary Internal Medicine*, 18, 311–321.

Crosara, S., Borgarelli, M., Perego, M., Haggstrom, J., La Rosa, G., Tarducci, A., & Santilli, R. A. (2010). Holter monitoring in 36 dogs with myxomatous mitral valve disease. *Australian Veterinary Journal*, 88, 386–392.

Detweiler, D. K., & Patterson, D. F. (1965). The prevalence and types of cardiovascular disease in dogs. *Annals of the New York Academy of Sciences*, 127, 481–516.

Detweiler, D. K., Patterson, D. F., Hubben, K., & Botts, R. P. (1961). The prevalence of spontaneously occurring cardiovascular disease in dogs. *American Journal of Public Health*, 51, 228–241.

Diana, A., Guglielmini, C., Pivetta, M., Sanacore, A., Di Tommaso, M., Lord, P. F., & Cipone, M. (2009). Radiographic features of cardiogenic pulmonary edema in dogs with mitral regurgitation: 61 cases (1998–2007). *Journal of the American Veterinary Medical Association*, 235, 1058–1063.

Egenvall, A., Bonnett, B. N., & Haggstrom, J. (2006). Heart disease as a cause of death in insured swedish dogs younger than 10 years of age. *Journal of Veterinary Internal Medicine*, 20, 894–903.

Ferasin, L., Crews, L., Biller, D. S., Lamb, K. E., & Borgarelli, M. (2013). Risk factors for coughing in dogs with naturally acquired myxomatous mitral valve disease. *Journal of Veterinary Internal Medicine*, 27, 286–292.

Ferasin, L., & Linney, C. (2019). Coughing in dogs: what is the evidence for and against a cardiac cough. *Journal of Small Animal Practice*, 60, 139–145.

Fine, D. M., Declue, A. E., & Reinero, C. R. (2008). Evaluation of circulating amino terminal-pro-B-type natriuretic peptide concentration in dogs with respiratory distress attributable to congestive heart failure or primary pulmonary disease. *Journal of the American Veterinary Medical Association*, 232, 1674-1679.

Fox, P. R. (2012). Pathology of myxomatous mitral valve disease in the dog. *Journal of Veterinary Cardiology*, 14, 103–126.

François, S., Valerie, C., Renaud, T., Sampedrano, C. S., Vassiliki, G., Audrey, P. N., & Pouchelon, J.-P. (2007). Chordae tendineae rupture in dogs with degenerative mitral

- valve disease: prevalence, survival, and prognostic factors. *Journal of Veterinary Internal Medicine*, 21, 258–264.
- Freeman, L. M. (2009). The pathophysiology of cardiac cachexia. *Current Opinion in Supportive and Palliative Care*, 3, 276–281.
- Fuentes, V. L. (2015). Echocardiography and doppler ultrasound. In F. W. K. Smith, L. P. Tilley, M. A. Oyama, & M. M. Sleeper (Eds.). *Manual of canine and feline cardiology*. (5th ed.). (pp. 77–92). St. Louis, Missouri: Elsevier.
- Glueck, C. J., Goldenberg, N., Budhani, S., Lotner, D., Abuchaibe, C., Gowda, M., Nayar, T., Khan, N., & Wang, P. (2011). Thrombotic events after starting exogenous testosterone in men with previously undiagnosed familial thrombophilia. *Translational Research*, 225–234.
- Guazzi, M., & Arena, R. (2010). Pulmonary hypertension with left-sided heart disease. *Nature Reviews Cardiology*, 7, 648–659.
- Guglielmini, C., Diana, A., Pietra, M., Di Tommaso, M., & Cipone, M. (2009). Use of the vertebral heart score in coughing dogs with chronic degenerative mitral valve disease. *Journal of Veterinary Medical Science*, 71, 9–13.
- Haggstrom, J., Hansson, K., Kvart, C., Pedersen, H. D., Vuolteenaho, O., & Olsson, K. (2000). Relationship between different natriuretic peptides and severity of naturally acquired mitral regurgitation in dogs with chronic myxomatous valve disease. *Journal of Veterinary Cardiology*, 2, 7–16.
- Haggstrom, J., Kvart, C., & Hansson, K. (1995). Heart sounds and murmurs: changes related to severity of chronic valvular disease in the cavalier king charles spaniel. *Journal of Veterinary Internal Medicine*, 9, 75–85.
- Hamlin, R. L. (1999). Pathophysiology of the failing heart. In P. R. Fox, D. Sisson, & N. S. Moise (Eds) *Textbook of canine and feline cardiology*. (2nd ed.). (pp. 205–215). Philadelphia, Pennsylvania: W. B. Saunders Company.
- Han, R. I., Black, A., Culshaw, G., French, A. T., & Corcoran, B. M. (2010). Structural and cellular changes in canine myxomatous mitral valve disease: an image analysis study. *Journal of Heart Valve Disease*, 19, 60–70.
- Han, R. I., Black, A., Culshaw, G. J., French, A. T., Else, R. W., & Corcoran, B. M. (2008). Distribution of myofibroblasts, smooth muscle-like cells, macrophages, and mast cells in mitral valve leaflets of dogs with myxomatous mitral valve disease. *American Journal of Veterinary Research*, 69, 763–769.
- Hansson, K., Haggstrom, J., Kvart, C., & Lord, P. (2009). Reader performance in radiographic diagnosis of signs of mitral regurgitation in cavalier King Charles spaniels. *Journal of Small Animal Practice*, 50, 44–53.
- Hansson, Kerstin, Häggström, J., Kvart, C., & Lord, P. (2002). Left atrial to aortic root indices using two-dimensional and M-mode echocardiography in cavalier king charles spaniels with and without left atrial enlargement. *Veterinary Radiology and Ultrasound*, 43, 568–575.
- Hasenfu, G. (1998). Animal models of human cardiovascular disease, heart failure and hypertrophy. *Cardiovascular Research*, 39, 60–76.
- Hezzell, M. J., Boswood, A., Chang, Y. M., Moonarmart, W., Souttar, K., & Elliott, J. (2012).

The combined prognostic potential of serum high-sensitivity cardiac troponin I and N-terminal pro-B type natriuretic peptide concentrations in dogs with degenerative mitral valve disease. *Journal of Veterinary Internal Medicine*, 26, 302–311.

Howe, L. M. (2015). Current perspectives on the optimal age to spay/castrate dogs and cats. *Veterinary Medicine: Research and Reports*, 6, 171.

Jung, S. W., Sun, W., Griffiths, L. G., & Kittleson, M. D. (2016). Atrial fibrillation as a prognostic indicator in medium to large-sized dogs with myxomatous mitral valvular degeneration and congestive heart failure. *Journal of Veterinary Internal Medicine*, 30, 51–57.

Keene, B. W., Atkins, C. E., Bonagura, J. D., Fox, P. R., Haggstrom, J., Fuentes, V. L., Oyama, M. A., Rush, J. E., Stepien, R., & Uechi, M. (2019). ACVIM consensus guidelines for the diagnosis and treatment of myxomatous mitral valve disease in dogs. *Journal of Veterinary Internal Medicine*, 1–14.

Kellihan, H. B., & Stepien, R. L. (2012). Pulmonary hypertension in canine degenerative mitral valve disease. *Journal of Veterinary Cardiology*, 14, 149–164.

King, D. L., Gopal, A. S., Keller, A. M., Sapin, P. M., & Schroder, K. M. (1994). Three-dimensional echocardiography: advances for measurement of ventricular volume and mass. *American Heart Association Journal*, 23, 172–179.

Kogure, K. (1980). Pathology of chronic mitral valvular disease in the dog. *Japanese Journal of Veterinary Science*, 42, 323–335.

Lamb, C. R., Wikeley, H., Boswood, A., & Pfeiffer, D. U. (2001). Use of breed-specific ranges for the vertebral heart scale as an aid to the radiographic diagnosis of cardiac disease in dogs. *Veterinary Record*, 148, 707–711.

Langhorn, R., & Willesen, J. L. (2016). Cardiac troponins in dogs and cats. *Journal of Veterinary Internal Medicine*, 30, 36–50.

Lester, W. M., Damji, A. A., Tanaka, M., & Gedeon, I. (1992). Bovine mitral valve organ culture: role of interstitial cells in repair of valvular injury. *Journal of Molecular and Cellular Cardiology*, 24, 43–53.

Lima, G. V. de, & Ferreira, S. F. (2017). N-terminal-pro brain natriuretic peptides in dogs and cats: a technical and clinical review. *Veterinary World*, 10, 1072–1082.

Lincoln, J., Lange, A. W., & Yutzey, K. E. (2006). Hearts and bones: shared regulatory mechanisms in heart valve, cartilage, tendon, and bone development. *Developmental Biology*, 294, 292–302.

Liu, A. C., Joag, V. R., & Gotlieb, A. I. (2007). The emerging role of valve interstitial cell phenotypes in regulating heart valve pathobiology. *American Journal of Pathology*, 171, 1407–1418.

Ljungvall, I., & Haggstrom, J. (2017). Adult-onset valvular heart disease. In S. J. Ettinger, E. C. Feldman & E. Côté (Eds), *Textbook of veterinary internal medicine*. (8th ed). (pp. 3033–3062). St. Louis, Missouri: Elsevier.

Ljungvall, I., Hoglund, K., Tidholm, A., Olsen, L. H., Borgarelli, M., Venge, P., & Haggstrom, J. (2010). Cardiac troponin I is associated with severity of myxomatous mitral valve disease, age, and C-reactive protein in dogs. *Journal of Veterinary Internal Medicine*, 24, 153–149.

Ljungvall, Ingrid, Ahlstrom, C., Hoglund, K., Hult, P., Kvart, C., Borgarelli, Ask, P., M.,

- Haggstrom, J. (2009). Use of signal analysis of heart sounds and murmurs to assess severity of mitral valve regurgitation attributable to myxomatous mitral valve disease in dogs. *American Journal of Veterinary Research*, 70, 604–613.
- Lord, P. F., & Suter, P. F. (1999). Radiology. In P. R. Fox, D. Sisson, & N. S. Moise (Eds.), *Textbook of canine and feline cardiology*. (2nd ed.). (pp. 107–129). Philadelphia, Pennsylvania: W. B. Saunders Company.
- Lord, P., Hansson, K., Kvart, C., & Haggstrom, J. (2010). Rate of change of heart size before congestive heart failure in dogs with mitral regurgitation. *Journal of Small Animal Practice*, 51, 210–218.
- Madron, E. (2016a). Assessment and quantification of acquired valvular regurgitation in dogs. In V. Chetboul, C. Bussadori, & E. Madron (Eds.), *Clinical echocardiography of the dog and cat*. (pp. 159–178). St Louis, Missouri: Elsevier.
- Madron, E. (2016b). Normal echocardiographic values: TM, 2D, and doppler spectral modes. In V. Chetboul, C. Bussadori, & E. Madron (Eds.), *Clinical echocardiography of the dog and cat*. (pp. 21–37). St Louis, Missouri: Elsevier.
- Madron, E. (2016c). Normal views: 2D, TM, spectral and colour doppler. In V. Chetboul, C. Bussadori, & E. Madron (Eds.) *Clinical echocardiography of the dog and cat* (pp. 3–19). St. Louis, Missouri: Elsevier.
- Malcom, E., Visser, L., Phillips, K., & Johnson, L. (2018). Diagnostic value of vertebral left atrial size as determined from thoracic radiographs for assessment of left atrial size in dogs with myxomatous mitral valve disease. *Journal of the American Veterinary Medical Association*, 253, 5–7.
- Markby, G., Summers, K. M., MacRae, V. E., Del-Pozo, J., & Corcoran, B. M. (2017). Myxomatous degeneration of the canine mitral valve: from gross changes to molecular events. *Journal of Comparative Pathology*, 156, 371–383.
- Matsuda, K., Ruff, A., Morinelli, T. A., Mathur, R. S., & Halushka, P. V. (2017). Testosterone increases thromboxane A2 receptor density and responsiveness in rat aortas and platelets. *American Journal of Physiology-Heart and Circulatory Physiology*, 267, 889–893.
- Mattin, M. J., Boswood, A., Church, D. B., & Brodbelt, D. C. (2019). Prognostic factors in dogs with presumed degenerative mitral valve disease attending primary-care veterinary practices in the United Kingdom. *Journal of Veterinary Internal Medicine*, 33, 432–444.
- Mattin, M. J., Boswood, A., Church, D. B., López-Alvarez, J., McGreevy, P. D., O'Neill, D. G., Thomson, P. J., Brodbelt, D. C. (2015). Prevalence of and risk factors for degenerative mitral valve disease in dogs attending primary-care veterinary practices in england. *Journal of Veterinary Internal Medicine*, 29, 847–854.
- Moonarmart, W., Boswood, A., Fuentes, V. L., Brodbelt, D., Souttar, K., & Elliott, J. (2010). N-terminal pro B-type natriuretic peptide and left ventricular diameter independently predict mortality in dogs with mitral valve disease. *Journal of Small Animal Practice*, 51, 84–96.
- Nakayama, H., Nakayama, T., & Hamlin, R. L. (2001). Correlation of cardiac enlargement as assessed by vertebral heart size and echocardiographic and electrocardiographic findings in dogs with evolving cardiomegaly due to rapid ventricular pacing. *Journal of Veterinary Internal Medicine*, 15, 217–221.
- Ohad, D. G., Rishniw, M., Ljungvall, I., Porciello, F., & Haggstrom, J. (2013). Sleeping and

resting respiratory rates in dogs with subclinical heart disease. *Journal of the American Veterinary Medical Association*, 243, 839–843.

Olsen, L. H., Fredholm, M., & Pedersen, H. D. (1999). Epidemiology and inheritance of mitral valve prolapse in dachshunds. *Journal of Veterinary Internal Medicine*, 13, 448–456.

Orton, E. C., Lacerda, C. M. R., & MacLea, H. B. (2012). Signaling pathways in mitral valve degeneration. *Journal of Veterinary Cardiology*, 14, 7–17.

Oyama, M. A., & Levy, R. J. (2010). Insights into serotonin signaling mechanisms associated with canine degenerative mitral valve disease. *Journal of Veterinary Internal Medicine*, 24, 27–36.

Oyama, M.A., Boswood, A., Connolly, D. J., Ettinger, S. J., Fox, P. R., Gordon, S. G., Rush, J. E., Sisson, D. D., Stepien, R. L., Wess, G., Zannad, F. (2013). Clinical usefulness of an assay for measurement of circulating n-terminal pro-b-type natriuretic peptide concentration in dogs and cats with heart disease. *Journal of the American Veterinary Medical Association*, 243, 71–82.

Oyama, M. A. (2013). Using cardiac biomarkers in veterinary practice. *Veterinary Clinics of North America: Small Animal Practice*, 43, 1261-1272.

Oyama, M. A., & Chittur, S. V. (2006). Genomic expression patterns of mitral valve tissues from dogs with degenerative mitral valve disease. *American Journal of Veterinary Research*, 67, 1307–1318.

Peddle, G. D., Singletary, G. E., Reynolds, C. A., Trafny, D. J., Machen, M. C., & Oyama, M. A. (2012). Effect of torsemide and furosemide on clinical, laboratory, radiographic and quality of life variables in dogs with heart failure secondary to mitral valve disease. *Journal of Veterinary Cardiology*, 14, 253–259.

Pedersen, H. D., & Haggstrom, J. (2000). Mitral valve prolapse in the dog : a model of mitral valve prolapse in man, 47, 234–243.

Pedersen, H. D., Lorentzen, K. A., & Kristensen, B. (1999). Echocardiographic mitral valve prolapse in cavalier king charles spaniels: epidemiology and prognostic significance for regurgitation. *Veterinary Record*, 144, 315–320.

Pyle, R. L., Abbott, J., & Maclean, H. (2004). Pulmonary hypertension and cardiovascular sequela in 54 dogs. *International Journal of Applied Research in Veterinary Medicine*, 2, 99–109.

Richards, J. M., Farrar, E. J., Kornreich, B. G., Moise, N. S., & Butcher, J. T. (2012). The mechanobiology of mitral valve function, degeneration, and repair. *Journal of Veterinary Cardiology*, 14, 47–58.

Riegger, A. J. G., & Liebau, G. (1982). The renin-angiotensin-aldosterone system , antidiuretic hormone and sympathetic nerve activity in an experimental model of congestive heart failure in the dog. *Clinical Science*, 62, 465–469.

Rishniw, M., & Erb, H. N. (2000). Evaluation of four 2-dimensional echocardiographic methods of assessing left atrial size in dogs. *Journal of Veterinary Internal Medicine*, 14, 429–435.

Rosenkranz, S., Gibbs, J. S. R., Wachter, R., De Marco, T., Vonk-Noordegraaf, A., & Vachiéry, J. L. (2016). Left ventricular heart failure and pulmonary hypertension. *European Heart Journal*, 37, 942–954.

- Ruige, J. B., Ouwens, D. M., & Kaufman, J. M. (2013). Beneficial and adverse effects of testosterone on the cardiovascular system in men. *Journal of Clinical Endocrinology and Metabolism*, 98, 4300–4310.
- Sahn, D. J., DeMaria, A., Kisslo, J., & Weyman, A. (1978). Recommendations regarding quantitation in M-mode echocardiography: results of a survey of echocardiographic measurements. *Circulation*, 58, 1072–1083.
- Sargent, J., Muzzi, R., Mukherjee, R., Somarathne, S., Schranz, K., Stephenson, H., Connolly, D., Brodbelt, D., & Fuentes, V. L. (2015). Echocardiographic predictors of survival in dogs with myxomatous mitral valve disease. *Journal of Veterinary Cardiology*, 17, 1–12.
- Serfass, P., Chetboul, V., Sampedrano, C. C., Nicolle, A., Benalloul, T., Laforge, H., Gau, C., Hébert, C., Pouchelon, J.-L., & Tissier, R. (2006). Retrospective study of 942 small-sized dogs: prevalence of left apical systolic heart murmur and left-sided heart failure, critical effects of breed and sex. *Journal of Veterinary Cardiology*, 8, 11–18.
- Serres, F., Chetboul, V., Tissier, R., Sampedrano, C. C., Gouni, V., Nicolle, A. P., & Pouchelon, J. L. (2007). Chordae tendineae rupture in dogs with degenerative mitral valve disease: prevalence, survival, and prognostic factors (114 cases, 2001-2006). *Journal of Veterinary Internal Medicine*, 21, 258–264.
- Serres, F. J., Chetboul, V., Tissier, R., Sampedrano, C. C., Gouni, V., Nicolle, A. P., & Pouchelon, J.-L. (2006). Doppler echocardiography–derived evidence of pulmonary arterial hypertension in dogs with degenerative mitral valve disease: 86 cases (2001–2005). *Journal of the American Veterinary Medical Association*, 229, 1772–1778.
- Sisson, D. D. (2004). Neuroendocrine evaluation of cardiac disease. *Veterinary Clinics Small Animal Practice*, 34, 1105–1126.
- Sisson, D., Kvart, C., & Darke, P. G. (1999). Acquired valvular heart disease in dogs and cats. In P. R. Fox, D. Sisson, & N. S. Moise, (Eds) *Textbook of canine and feline cardiology* (2nd ed.). (pp. 536–565). Philadelphia, Pennsylvania: W. B. Saunders Company.
- Stepien, R. L. (2009). Pulmonary arterial hypertension secondary to chronic left-sided cardiac dysfunction in dogs. *Journal of Small Animal Practice*, 50, 34–43.
- Stern, J. A., & Meurs, K. M. (2017). Myocardial disease. In S. J. Ettinger, E. C. Feldman & E. Côté (Eds.), *Textbook of veterinary internal medicine* (8th ed.). (pp. 3071–3087). St Louis, Missouri: Elsevier.
- Strickland, K. N. (2015). Pathophysiology and therapy of heart failure. In F. W. K. Smith, L. P. Tilley, M. A. Oyama, & M. M. Sleeper (Eds.), *Manual of canine and feline cardiology*. (5th ed.). (pp. 287–312). St. Louis, Missouri: Elsevier.
- Strohm, L. E., Visser, L. C., Chapel, E. H., Drost, W. T., & Bonagura, J. D. (2018). Two-dimensional, long-axis echocardiographic ratios for assessment of left atrial and ventricular size in dogs. *Journal of Veterinary Cardiology*, 20, 330–342.
- Swenson, L., Haggstrom, J., Kvart, C., & Juneja, R. (1996). Relationship between parental cardiac status in cavalier king charles spaniels and prevalence and severity of chronic valvular disease in offspring. *Journal of the American Veterinary Medical Association*, 208, 2009–2012.
- Tarnow, I., Olsen, L. H., Kvart, C., Hoglund, K., Moesgaard, S. G., Kamstrup, T. S., Pedersen, H. D., & Haggstrom, J. (2009). Predictive value of natriuretic peptides in dogs with mitral valve disease. *Veterinary Journal*, 180, 195–201.

- Thomas, W. P., Gaber, C. E., Jacobs, G. J., Kaplan, P. M., Lombard, C. W., Moise, N. S., & Moses, B. L. (1994). Recommendations for standards in transthoracic two-dimensional echocardiography in the dog and cat. *Journal of Veterinary Internal Medicine*, 35, 173–178.
- Tidholm, A., Bodegard-Westling, A., Hoglund, K., Ljungvall, I., & Haggstrom, J. (2011). Comparisons of 2 and 3-Dimensional echocardiographic methods for estimation of left atrial size in dogs with and without myxomatous mitral valve disease. *Journal of Veterinary Internal Medicine*, 25, 1320–1327.
- Uechi, M. (2012). Mitral valve repair in dogs. *Journal of Veterinary Cardiology*, 14, 185–192.
- Vitt, J. P., Gordon, S., Fries, R. C., Rhinehart, J. D., Achen, S. E., Sosa, I., Estrada, A. H., Carlson, J. A., Winter, R. L., Kadotani, S., & Lamb, K. E. (2017). Utility of VHS to predict echocardiographic epic trial inclusion criteria in dogs with myxomatous mitral valve disease: a retrospective multicentre study. In *Research Communications of the 27 th European College of Veterinary Internal Medicine - Companion Animals Congress, Saint Julian's, Malta, 14-16 September 2017*. pp. 540. *Journal of Veterinary Internal Medicine*.
- Vlaming, A., Sauls, K., Hajdu, Z., Visconti, R., Mehesz, A. N., Levine, R. A., Slaughaupt, S. A., Hagege, A., Chester, A., Markwald, R. R., Norris, & R. A. (2015). Atrioventricular valve development: new perspectives on an old theme. *Differentiation*, 84, 103-116.
- Ware, W. A., & Bonagura, J. D. (1999). Pulmonary edema. In P. R. Fox, D. Sisson & N. S. Moise (Eds.), *Textbook of canine and feline cardiology*, (2nd ed). (pp. 251–264). Philadelphia, Pennsylvania: W. B. Saunders.
- Whitney, J. C. (1974). Observations on the effect of age on the severity of heart valve lesions in the dog. *Journal of Small Animal Practice*, 15, 511–522.
- Wess, G., & Torti, M. (2018). Arrhythmias in canine cardiomyopathies and valvular heart disease. In R. Willis, P. Oliveira, & A. Mavropoulou (Eds.), *Guide to canine and feline electrocardiography*. (pp. 285-296). West Sussex, UK: Willey Blackwell.
- Yun, K. L., Niczyporuk, M. A., Sarris, G. E., Fann, J. I., & Miller, D. C. (1991). Importance of mitral subvalvular apparatus in terms of cardiac energetics and systolic mechanics in the ejecting canine heart. *Journal of Clinical Investigation*, 87, 247–254.

ATTACHMENTS

Table 1. Breed prevalence among 582 dogs diagnosed with MMVD

Breeds	Case number (%)
Airedale	3 (0.52)
Basset Hound	1 (0.17)
Beagle	5 (0.86)
Bearder collie	2 (0.34)
Bichon Frisé	14 (2.42)
Border collie	19 (3.28)
Border terrier	3 (0.52)
Cairn terrier	6 (1.04)
Cavalier king charles spaniel	176 (30.4)
Chihuahua	14 (2.42)
Chinese crested	1 (0.17)
Cross breed	85 (14.68)
Dalmatian	1 (0.17)
Daschshund	10 (1.73)
English bull terrier	1 (0.17)
English Cocker spaniel	57 (9.84)
English springer spaniel	8 (1.38)
Fox terrier	3 (0.52)
Glen of Imaal terrier	1 (0.17)
Griffon Bruxelois	3 (0.52)
Hungarian hound	1 (0.17)
Irish terrier	1 (0.17)
Italian greyhound	1 (0.17)
Jack Russel terrier	25 (4.32)
Japanese Chin	1 (0.17)
Japanese Spitz	3 (0.52)
Labrador retriever	1 (0.17)
Lakeland terrier	1 (0.17)
Lancashire Heeler	4 (0.69)

Table 1. Breed prevalence among 582 dogs diagnosed with MMVD (continuation)

Lhasa Apso	6 (1.04)
Lurcher	3 (0.52)
Maltese	2 (0.34)
Miniature Poodle	3 (0.52)
Miniature Schnauzer	20 (3.45)
Norfolk terrier	2 (0.34)
Papillon	1 (0.17)
Parson Russel terrier	1 (0.17)
Patterdale terrier	1 (0.17)
Pekingese	2 (0.34)
Pomeranian	1 (0.17)
Pug	2 (0.34)
Scottish terrier	2 (0.34)
Shetland sheepdog	6 (1.04)
Shih Tzu	21 (3.63)
Staffordshire bull terrier	7 (1.21)
Standard Poodle	1 (0.17)
Tibetan spaniel	2 (0.34)
Tibetan terrier	4 (0.69)
Toy Poodle	3 (0.52)
West Highland White terrier	16 (2.76)
Whippet	6 (1.04)
Yorkshire terrier	19 (3.28)
Total	582